← The Medical Advisor

Q

Your Trusted Science-backed Resource for Health, Nutrition, Beauty, and Lifestyle since 2012

HOME

E-SHOP

COVID-19

CANCER

VITAMINS AND SUPPLEMENTS

Fenbendazole Cancer Success Stories: 83 Case Reports Compilation (January 2025 Edition)



By Editorial Team - January 08, 2025

Contents:

- Editor's Preface
- Introduction
- Fenbendazole Case Series Compilation (alphabetical)
 - 1. Breast Cancer Success Stories (8 cases)
 - 2. Brain Cancer (Glioblastoma)
 - 3. Bile Duct Cancer (Cholangiocarcinoma)
 - 4. Bladder Cancer Success Stories (2 cases)
 - 5. Cervical Cancer
 - 6. Colorectal Cancer (9 cases)
 - 7. Esophageal and Stomach cancer
 - 8. Fatty Tumour
 - 9. Gastric (Stomach) cancer (2 cases)
 - 10. Head and Neck Cancer
 - 11. Kidney Cancer Case Series (7 cases)
 - 12. Liver Cancer (2 cases)
 - 13. Lung Cancer (11 cases)
 - 14. Lymphoma (4 cases)
 - 15. Multiple Myeloma
 - 16. Oral Cancer
 - 17. Ovarian Cancer (2 cases)
 - 18. Pancreatic Cancer (9 cases)
 - 19. Prostate Cancer (9 cases)
 - 20. Sarcoma (2 cases)

- 21. Skin Cancer (5 cases)
- 22. Throat Cancer
- 23. Thymus cancer
- 24. Tongue Cancer
- 25. Turbo Cancer
- 26. Uterine cancer
- Conclusion

Editor's Preface

We began this article with only a few cases, and now it has expanded to include more than 80 case reports from various sources.

Let's begin with the conclusion—one you may have heard from mainstream media channels or conventional cancer specialists:

- We shall wait for bigger and better quality evidence before we can make formal recommendations.
- There's no evidence that fenbendazole works or the effectiveness is yet to be proven?
- There are no randomized controlled trials of fenbendazole?
- This is 'false hope'. When something is too good to be true, is too good to be true?

You may have found this piece through a link shared on social media rather than via mainstream media outlets or major search engines. Why is that?

Unlike traditional platforms, social media often allows for the rapid sharing of niche or underrepresented stories, enabling content like this to reach audiences that might otherwise miss it.

Cancer cases are normally discussed within family members together with their doctors. In a nutshell, you will be facing two conflicting recommendations from various professional groups. One for and the other against fenbendazole.

So, what are accurate and inaccurate facts? That will depend on science and research. However, science and research can be manipulated and is subjected to bias. Therefore, it is wise to do your own research in consultation with your trusted doctor. Unfortunately, some of the references used by many media channels are based on outdated studies, or a biased selection of studies based on the narrative that they would like to support.

According to the The Cochrane Review's editor-in-chief, Karla Soares-Weiser:

"For each measure, though, lack of evidence of effectiveness is not evidence that the interventions are ineffective. Rather, the details of these reviews show why there may never be strong evidence regarding the effectiveness of individual behavioural measures when deployed, often in combination, in a general population living in the complex, diverse circumstances of individuals' everyday lives. Waiting for strong evidence is a recipe for paralysis. Public health officials must, instead, take measured gambles, based on circumstantial evidence from the reviewed studies and other sources. When protecting the public from harm is the objective, public health officials must act in a precautionary manner to take action even when evidence is uncertain (or not of the highest quality), particularly when the harms and costs of such action are likely limited." - (source)

Even if the chance of fenbendazole helping is small, individuals have the right to explore it as an option. Dr. John Campbell, a health educator with over 3 million YouTube followers, aptly concluded in his video on fenbendazole and ivermectin for cancer that:

People have the right to try. They could try these drugs...and we could look at them over a long period of time. We could build up national cohorts of tens of thousands of patients in no time at all...

and then we can hand it over to our statisticians and the statisticians can tell us mathematical truth based on these potential prospective observations. This could be done in my view and it should be done.

The inspiring testimonials (below) you are about to read are shared by individuals who have generously recounted their remarkable journeys with the hope of motivating and uplifting fellow patients. Do take note that these case studies are not peer-reviewed and the content is provided 'as is' and therefore may appear as unstructured and raw.

It's essential to acknowledge that while these case studies offer incredible hope, the Fenbendazole protocol isn't a universal cancer solution.

Our focus is on effective treatments or treatment strategies. We are not biased for or against any treatment option such as whether they are conventional treatments (e.g. surgery, radiation, chemo, immunotherapy) or the natural approaches. The goal is to offer the most effective and safe options for you or your loved ones.

This article is not intended to be your ultimate reference guide but rather a step in your journey toward better health and supporting others. We're confident you'll find valuable insights from other resources as well.

Last but not least, if you have stage 4 cancer, don't lose hope. Your story could be an inspiring

success.

Introduction

Fenbendazole, often referred to as FenBen, is an anthelminthic medication initially developed to eliminate roundworms and pinworms in animals and humans.

Fenbendazole is a broad spectrum anthelmintic used against gastrointestinal parasites including: giardia, roundworms, hookworms, whipworms, the tapeworm genus Taenia (but not effective against Dipylidium caninum, a common dog tapeworm), pinworms, aelurostrongylus, paragonimiasis, strongyles, and strongyloides that can be administered to sheep, cattle, horses, fish, dogs, cats, rabbits, most reptiles, freshwater shrimp tanks as planaria and hydra treatments, as well as seals.

Common brand names include Pancur, Panacur C and Safe-Guard.

Note: In everyday conversations within the fenbendazole communities, you might encounter Fenbendazole referred to as Phenbendazole, Panacur or SafeGuard. This interchangeability is representative of the common use of the trademarked name; it signifies a consensus within these circles that these terms denote the same medication. Fenbendazole is the active ingredient in all these products. Molecular formula for fenbendazole is C15H13N3O2S.

However, it is also being used by humans in a cancer treatment method known as the Joe Tippens Fenbendazole Protocol.

Although first introduced in 1961, it wasn't until 2009 that FenBen's potential as a cancer treatment was discovered during a glioblastoma (GBM) study at Johns Hopkins University. Since then, numerous case reports have demonstrated FenBen's effectiveness in treating various cancers, including lung, kidney, liver, breast, prostate, melanoma, bone, ovary, colon, and brain tumors.

Related: Top 10 Cancer Fighting Supplements

Fenbendazole Case Series Compilation

We have compiled a list of fenbendazole and cancer case reports below, categorised by different cancer types alphabetically.

1. Breast Cancer and Fenbendazole Success Stories (8 Cases)

Case 8: Stage 4 metastatic breast cancer (Jan 2025 Update)

Carla shared on X/Twitter:

"Diagnosed Stage 4 metastatic breast cancer in November of 2022. Started Fenbendazole right away and also switch it up one week a month with ivermectin. I've been cancer free for over a year!"

Case 7: IVERMECTIN and MEBENDAZOLE* Testimonial - 69 year old USA Stage 4 Breast Cancer patient with metastases to liver and bones on Enhertu (December 2024)

Dr William Makis shared on X/Twitter:

IVERMECTIN and MEBENDAZOLE* Testimonial - 69 year old USA Stage 4 Breast Cancer patient with metastases to liver and bones on Enhertu

69 year old woman with Stage 4 Breast Cancer to liver and bones

Had 2 treatments of Enhertu with Ivermectin 36mg and Mebendazole 500mg a day for 3 weeks

CEA dropped from 148.4 to 83.9 (that's a 43% drop!!)

What is Enhertu?

"Enhertu, generically known as fam-trastuzumab deruxtecan-nxki, is an antibody-drug conjugate (ADC) designed for targeted cancer therapy, particularly for cancers expressing the HER2 protein on their cell surface"

Grok will tell you that it wasn't Enhertu that did this:

"In summary, while there is some indication from patient experiences that Enhertu might lead to reduced CEA levels in some individuals, this is not a guaranteed or direct effect of the drug." That 43% drop in tumor marker CEA was due to the Ivermectin and Mebendazole addition to the treatment regimen.

I share these to show what optimizing Cancer Treatment looks like (especially in Stage 4 Cancer patients). This is cutting edge work not being done at any Cancer Centre in the United States or Canada.

Note: Although technically mebendazole is not the same as fenbendazole, both mebendazole and fenbendazole are part of a larger group of drugs known as benzimidazole, which are anthelmintic drugs (i.e., drugs that kill parasitic worms).

*The class of drugs known as benzimidazoles includes fenbendazole, mebendazole, albendazole and flubendazole

Fenbendazole and mebendazole are similar in that they both eliminate parasitic worms, but there is a difference. Mebendazole is approved for human consumption by the FDA, while fenbendazole is only approved for veterinary use and has not been approved for human use.

Mebendazole is the form that is approved for human use while fenbendazole is approved for veterinary use. The main difference is the cost. Mebendazole is expensive ~\$450 per pill (two pills of mebendazole cost just \$4 in the UK.), while fenbendazole is inexpensive ~48 cents per 222 mg free powder dose (Williams, 2019). Albendazole is the form used to treat intestinal parasites in India and these cost 2 cents per pill.

While most of the pre-clinical research uses mebendazole, probably because it is the FDA-approved-for-humans form of fenbendazole, virtually most of the self-treating clinical reports involve the use of fenbendazole.

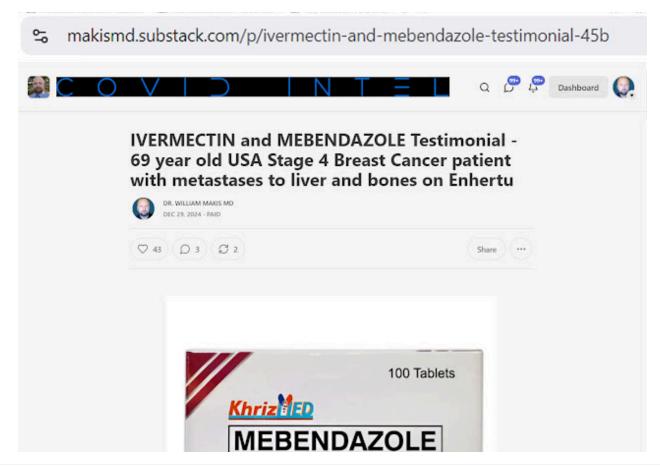

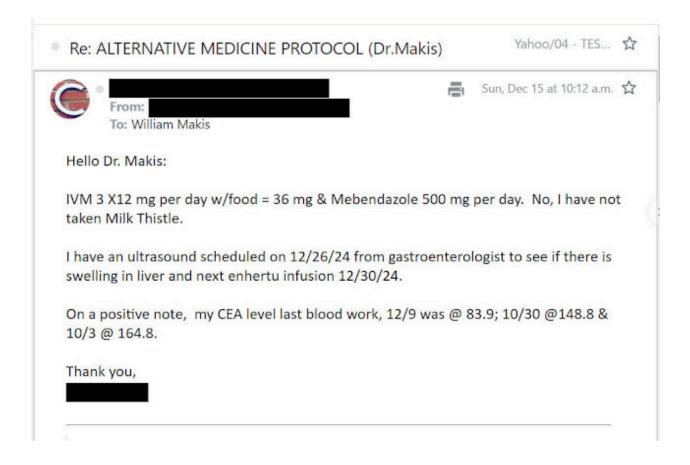

Case 6: IVERMECTIN, FENBENDAZOLE and LACTOFERRIN Testimonial - 70 year old Stage 4
Breast Cancer patient with bone and brain metastases (December 2024)

Dr William Makis shared on X/Twitter:

IVERMECTIN, FENBENDAZOLE and LACTOFERRIN Testimonial - (SPAIN) 70s year old Stage 4 Breast Cancer patient with bone and brain metastases sees dramatic improvements in Quality of Life!

70s year old Stage 4 Breast Cancer patient with bone and brain metastases.

Family reached out to me.

We started a protocol:

- Ivermectin 1mg/kg/day
- Fenbendazole 444mg/day 6 days a week
- Lactoferrin 1000mg/day

Sometimes it's the quality of life improvements you can see right away:

- "Pain gradually decreasing" (requiring less pain medications
- "Starting to get up and walk around the house" Increased mobilit
- "being able to sleep on her side, which she couldn't do before"
- "willing to do things" (improved mood)
- "she can get up alone from bed and sofa" (improved strenght)
- "blood test results showing good improvements" (improved blood work)

And my favorite:

"Her Oncologist was very surprised to see her well, with lucidity and with enough mobility"

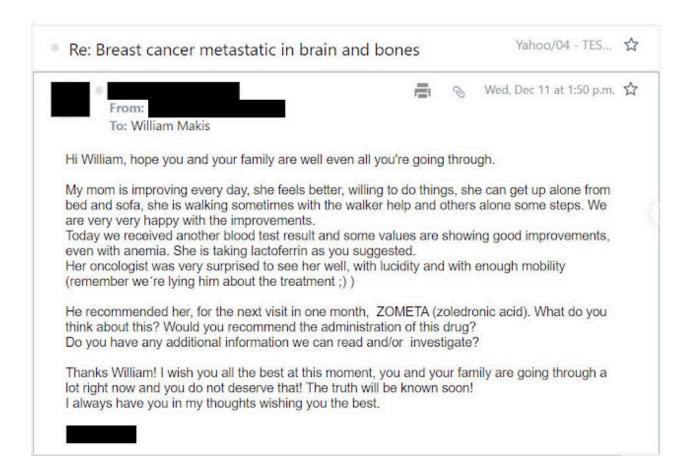

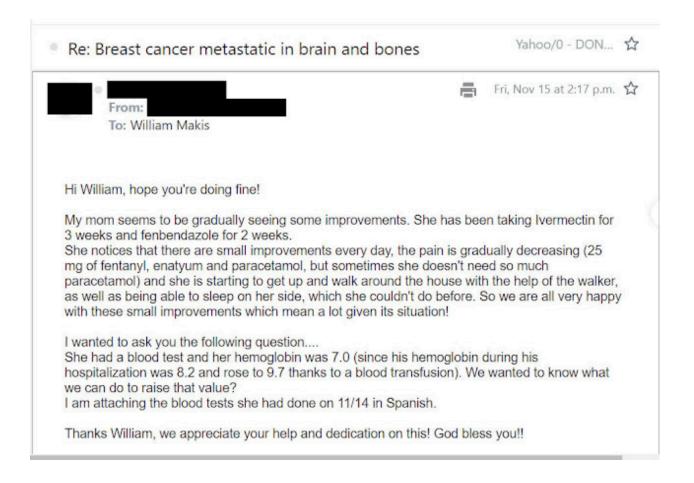

Case 5: July 2024 (Last Update)

I found a breast cancer lump in my left breast in 2016. I stupidly allowed my doctor to biopsy the lesion, which broke the capsule around it. This may have permitted the cancer to spread to the nodes, making me Stage 2 with three positive lymph nodes. The doctors had said the lump was too big to do a lumpectomy. I should have done cryotherapy to treat the nodule but chose instead to have a bilateral mastectomy with reconstruction in one procedure to avoid repeated MRIs and constant worry. After surgery, they recommended tamoxifen, chemo, and radiation. I refused it all and was treated with diet, DIM supplements, vitamin D, stress reduction, psychological counseling, and spiritual work.

In early 2022, I began to have a cough and shortness of breath. My chest x-ray showed a large right pleural effusion (fluid around my lung), and when it was sampled using a needle, it contained malignant breast cancer cells. My scans showed mediastinal lymph nodes (in the chest's center), a nodule in the right upper lung lobe, and a lymph node in each armpit.

To breathe, I was forced for a time to have the fluid around my lungs extracted with a needle every two weeks. This was despite using hyperbaric oxygen therapy, a detox supplement regimen, and other treatments, including green tea, vitamin C infusions, ozone therapy, high-

dose melatonin, green tea capsules, ketogenic diet, infrared sauna, and quantum biofeedback. Quantum biofeedback is an advanced system. It is different from other biofeedback that works on arousal states. Instead, it works on frequencies using a complex computer algorithm program that can be used diagnostically and therapeutically. I also began daily ivermectin (IVM) and beta-carotene supplements.

Within four months of starting IVM, the fluid stopped forming around my lungs. My PET scan six months after beginning ivermectin showed no active cancer in any fluid, no nodule in the lung, and just a couple of lymph nodes that were below the active cancer metabolic threshold.

I then (stupidly) tapered the ivermectin dose to 30 mg twice a week. I was taking so many supplements and foods that I could not tell what was working. The pleural effusion recurred about three to four months after reducing the ivermectin. It was in my left lung this time, and the mediastinal lymph nodes reappeared. I had missed the importance of ivermectin in my overall treatment plan.

In August 2023, I visited the Hope 4 cancer clinic in Cancun, but it was an expensive disaster that did nothing to help me. I again started requiring weekly pleural taps and eventually needed a Pleurex catheter to drain the fluid daily. My left lung was my only normal lung after damage to my right lung in 2022 from the constant fluid and subsequent lung collapse.

From September 2023 until July 2024, I took 120mg of IVM daily plus fenbendazole 444mg daily. Six months later, fluid stopped forming around my left lung. However, I started developing teeth staining, and after about five months, my blood enzymes showed liver dysfunction. After a 10-day break from both medications and restarting them at lower doses, I felt better. My PET/CT scans in March 2024 and July 2024 showed no cancer metabolic activity and no evidence of cancer or lymph nodes anywhere, and my follow-up scans are planned for October 2024. I now take 45mg of ivermectin five days a week, none on the weekend, and fenbendazole 440 mg twice a week.

Read More: BREAST CANCER, IVERMECTIN, FENBENDAZOLE AND TIPS FOR OTHER CANCERS - DR KATRINA LEWIS

Case 4: September 2024 (Last Update)

"I had metastatic breast cancer that spread to my bones. I was in the hospital most of Jan/Feb of this year. Couldn't walk without assistance and was in excruciating pain" "I had heard about Fenben through a friend and decided to finally give it a try" "My markers were dropping and my PET scans were showing significant improvements" "I never would have expected to hear No active cancer this soon"

Sep.6, 2024: "Just found out that I am Cancer Free today!!"

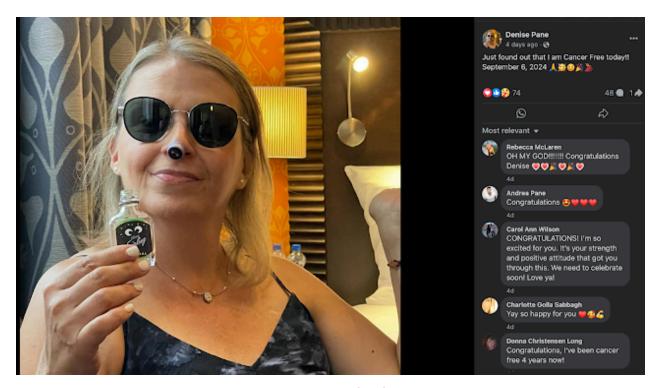

Source: Facebook

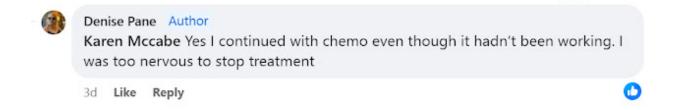

Recent Activity



Denise Pane ☐ replied to her own comment: "Selda Asan Congratulations to you for starting ☐. I started the same way, with 222mg 3x's a week. Every two weeks or so I upped my days and dose. I had a slow start but had good results from early on. Every Petscan was better than the last. My markers kept dropping too. I wish you and everyone out there suffering with this, a great outcome. ⚠☐"



Denise Pane replied to her own comment: "Patrice Marie I plan on continuing my same protocol- I may lower the dose to 1500mg. I got up to 1,750mg."



Denise Pane ▶ Fenbendazole - Cancer Support Group

Hello everyone, this is my first post on here. I am happy to say that I am Cancer Free as of yesterday September 6, 2024! 📸. Thad metastatic breast cancer that spread to my bones. I was in the hospital for most of Jan/Feb of this year. Couldn't walk without assistance and was in excruciating pain. I was told this would be my new normal. I had heard about Fenben through a friend and decided to finally give it a try. I had great results shortly after. My markers were dropping and my Petscans were showing significant improvements. I never would have expected to hear No active cancer this soon. I've been following this group but haven't had the guts until now to make a post. Thank you to everyone on here who share their stories. You have no idea how inspiring your words are. It's what kept me going and feeling positive about my own journey. Best wishes to you all and thank God for Fenben!!





Case 1: December, 2022

Condition: Stage 4 ER+PR+HER2- Metastatic Breast Cancer to bones

A friend told me about the Joe Tippens Protocol and ivermectin the day after I got my diagnosis for a third bout with breast cancer. I started both immediately. I saw my oncologist a week later. She added Faslodex, Kisgali, and Femara. She supported me added the JTP and the ivermectin. In 8 weeks I was in remission as measured by my CA2729. At week 11, a PET scan showed NED.

Which of the protocol components did you use? Fenbendazole, Curcumin, CBD/ cannabis Oil, Berberine, Other

Other supplements used: 12 mg ivermectin daily

Which conventional treatments did you do? Hormone therapy

Case 2: March, 2022

In 2018, I experienced heavy fatigue most of the time. It almost felt as if I got weaker and weaker as the days went by. I felt this lump on the side of my breast and got it checked out right away. I received the news that I have stage 4 metastatic breast cancer Mets to lymph nodes, liver and bone In my upper shoulder.

Case 3: June, 2021

Three years ago I received a lumpectomy, which is when the cancer gets removed from a part of the breast tissue. The surgery was successful and I was declared free of any cancer back then, till about two years later I was diagnosed with stage 4 breast cancer with Mets to lymph nodes, bones, and bone marrow. It basically spread all over my body. This was terrifying at the time and I felt there was no way to win this battle.

With no options left, I decided to go onto the Joe Tippens protocol, and followed it for a whole good year before I received my PET scan results stating that I am cancer free! And to make this even more insane to think of – I wasn't receiving any form of chemo or radiation ever during the recovery process, the only medication I consumed alongside following this protocol was hormone blockers.

I however got very sick in the beginning stages of using this protocol and started using Serrapeptase (an enzyme) along with it, which seems to have taken all side effects away. I gained my strength back and my blood tests were normalized on every account. After being only 6 months on the protocol more than half of my cancer disappeared. Here is a brief idea of what my protocol looked like:

- Serrapeptase (as I wake up)
- Fenben, Vit D and Vit K, Quercetin with Zinc (at noon)
- Turkey tail mushrooms & Letrozole (also at noon)
- RSO (before bedtime, but a very little amount)

I only removed refined sugars and corn syrup from my daily diet and other than that, I just continued with my activities of daily living. This combination of supplements along with the fenben really did the magic and I will continue to follow this lifestyle to prevent any evidence of disease to show up!

Video Testimonial of Breast Cancer (Triple Negative Breast Cancer) Recovery with Fenbendazole Protocol



2. Brain Cancer (Glioblastoma), Fenbendazole and Ivermectin

Case sharing by Michelle Wright (X/Twitter):

The reading of the results has been posted!! There is a whole lot that I DON'T understand, but I can understand enough to see that THERE HAS BEEN IMPROVEMENT!! I appreciate all of the prayers and well wishes! For anyone that isn't up to date- my Dad was diagnosed with Glioblastoma in April of this year. He had completed one full round of chemo and radiation, and at the beginning of August he was not well. I won't go into detail. However, I had been doing a lot of research and one of the AWESOME pages I found here was @JohnDParody I went with a protocol that I felt was best and got my Dad started on a journey with Ivermectin and Fenbendazole. He HAS continued his chemo treatments, but I 100% believe it has been that being used in combination with the Ivermectin and Fenben that has gotten him where he is today. I've been here, and I've watched him improve daily. I do not have pictures of the scans themselves, because they're not posted on the portal. But if anyone would like to compare it to any of his previous readings, I can get those as well. I'm going to go celebrate with my Dad.

HCA FL BAYONET POINT HOSP HCA FL BAYONET POINT HOSP

14000 FIVAY RD HUDSON FL. 34667

PHONE #: 727-869-5420 FAX #: 727-869-5493 Name: , JOHN
Phys: MD
DOB: 09/02/1959 Age: 65 Sex: M
Acct: Loc:

Exam Date: 10/15/2024 Status: DEP CLI

Radiology No: Unit No: Y000584990

EXAMS:

007044447 MR BRAIN W/WO CONTRAST

CLINICAL HISTORY: History of glioblastoma in the right temporal

PROTOCOL: MRI brain without and with 20 mL Dotarem intravenous contrast.

COMPARISON: Prior brain MRI dated 5/28/2024, 4/26/2024, 4/24/2024, and 3/31/2024. Prior CT head dated 9/4/2024, 9/3/2024, 4/25/2024, 4/23/2024. Prior CTA head/neck 9/3/2024, 4/23/2024.

FINDINGS:

Brain parenchyma:

No restricted diffusion suggestive of new acute infarct. Redemonstration of cystic and solid mass throughout the right temporal lobe and extending slightly within the periventricular right parietal lobe to abut the occipital horn and temporal horns of the right lateral ventricle. Associated edema throughout the right temporal lobe and parietal lobe is more extensive along the posterior aspect (series 6, image 14-21) to involve the U fibers. Extension along the splenium is slightly decreased since prior exam. Minimal increase along the thalamus. Associated restricted diffusion involving the right temporal lobe mass is slightly less conspicuous in the peripheral enhancing components when compared to prior exam. Previously seen faint increased diffusion signal in the ependymal regions and along the genu no longer appreciated. When evaluating enhancement on spin-echo imaging, favor slight decrease in thickness of the peripheral enhancement in the inferior component of the mass when compared to prior exam (for example series 10, image 11 when compared to prior exam series 11, image 13/series 10, image 10 when compared to prior exam series 11, image 12). Although difficult to measure size of the mass given distribution, favor slight decrease in size of the central

cystic component. Mass effect on the right lateral ventricle appears decreased superiorly when compared to prior exam. Difficult to evaluate the anterior right temporal horn versus cystic component of the mass which appears increased (series 5, image 13 when compared to series 5, image 15). Inferior mass effect on the third ventricle is improved. Leftward midline shift is not appreciated at the level of the septum pellucidum (previously measured 4 mm). Minimal leftward midline shift at the level of the third ventricle is improved. There is decrease in parenchymal enhancement of the lateral ventricles when compared to prior exam with persistent linear enhancement involving the frontal horns. New additional enhancement is not appreciated. The previously seen edema in the mesial temporal lobe is slightly improved. Faint increased FLAIR signal along the genuine the PAGE 1 Signed Report (CONTINUED) HCA EL BAYONET POTNT HOSP Name: HCA FL BAYONET POINT HOSP Phys: 14000 FIVAY RD DOB: 09/02/1959 HUDSON FL. 34667 Acct: Exam Date: 10/15/2024 Status: DEP CLI PHONE #: 727-869-5420 FAX #: 727-869-5493 Radiology No: Unit No: Y000584990 EXAMS: 007044447 MR BRAIN W/WO CONTRAST periventricular white matter of the frontal lobes is unchanged. T2/FLAIR hyperintensity in the posterior periventricular white matter of the left occipital lobe is slightly more conspicuous

from prior exam.

Foci of susceptibility associated with the right temporal lobe mass or slightly decreased from prior exam. No new abnormal susceptibility.

Ventricles/extra-axial spaces: Mass effect on the temporal horn of the right lateral ventricle appears slightly improved anteriorly, however the anteriormost component is questionably slightly dilated when compared to prior exam (series 8, image 17). The left lateral ventricle and third ventricle appear

3. Bile Duct Cancer (Cholangiocarcinoma)

Dr William Makis shared on X/Twitter (December 2024 update):

IVERMECTIN and FENBENDAZOLE Testimonial - 53 year old Stage 4 Cholangiocarcinoma Cancer patient with 15cm tumor declared "Cancer Free" after reaching out to me 14 months ago!!

This is a very special story.

53 year old Canadian Cancer patient diagnosed with Stage 4 Cholangiocarcinoma, metastatic to liver in March 2023. Multiple lesions, largest 15cm.

Patient had chemo and reached out to me in October 2023

"I was taken off the bag of immunotherapy because the tumour didn't shrink"

"Second oncologist...was worse than the oncologist I have now...told me my supposed mortality chart and to watch for "the end" because I'd be lucky to make it to summer (2024)"

"I'm terrified...I'm losing hope"

I replied on Nov.3, 2023:

"Don't lose hope..

Ivermectin is 1mg/kg/ or 2mg/kg daily Fenbendazole is typically 444mg daily Melatonin is 100mg-300mg daily" (see note below)

Life went on...then I get an email in July 2024:

"I'm still here thanks to you:)"

We went to work. Oncologists were pressuring to give her more and more chemo.

In November 2023, she had started Fenbendazole 444mg (Panacur) and Melatonin 100mg

In August 2024 we added 150mg of Ivermectin or 2.5m/kg/day, and CBD-THC Oil.

You heard that right. Ivermectin 2.5mg/kg/day.

And then...

December 12, 2024: "Cancer Free".

Note: "Melatonin induces apoptosis in cholangiocarcinoma cell lines by activating the reactive oxygen species-mediated mitochondrial pathway" (source)

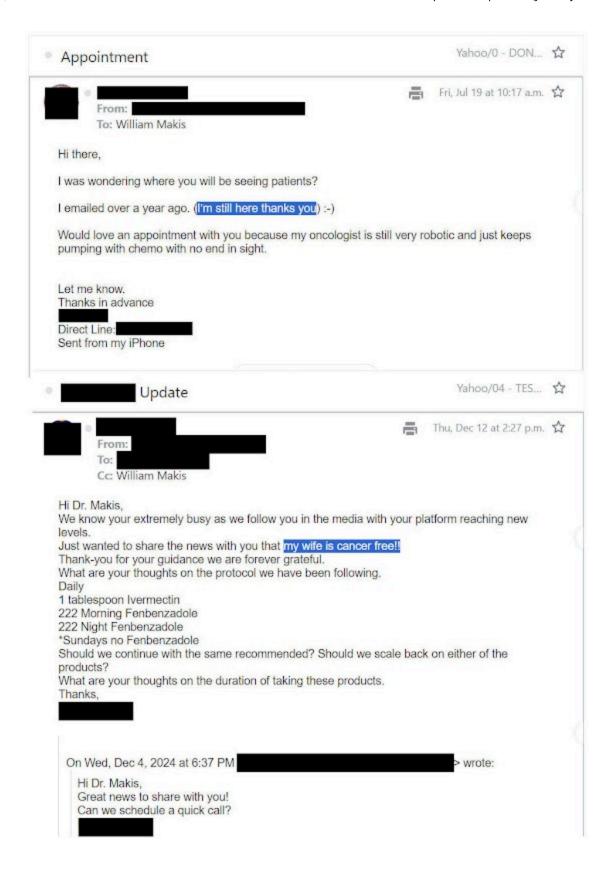

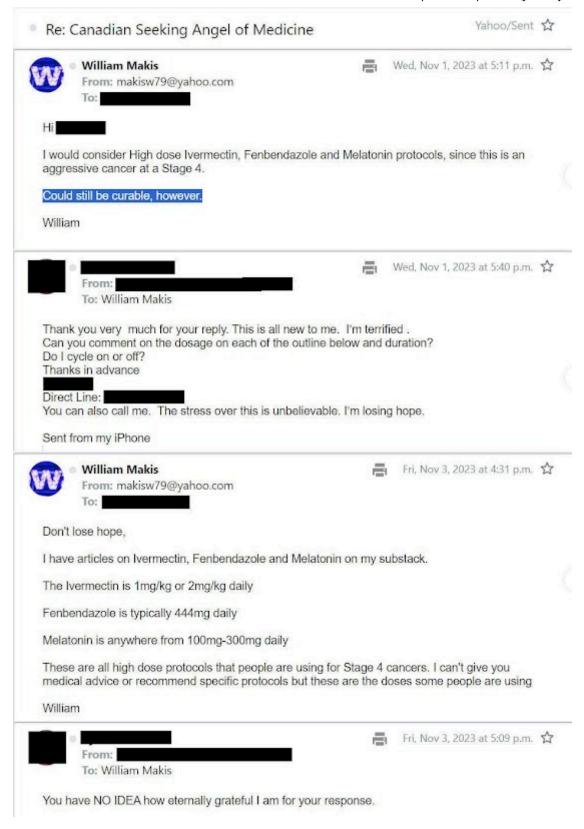

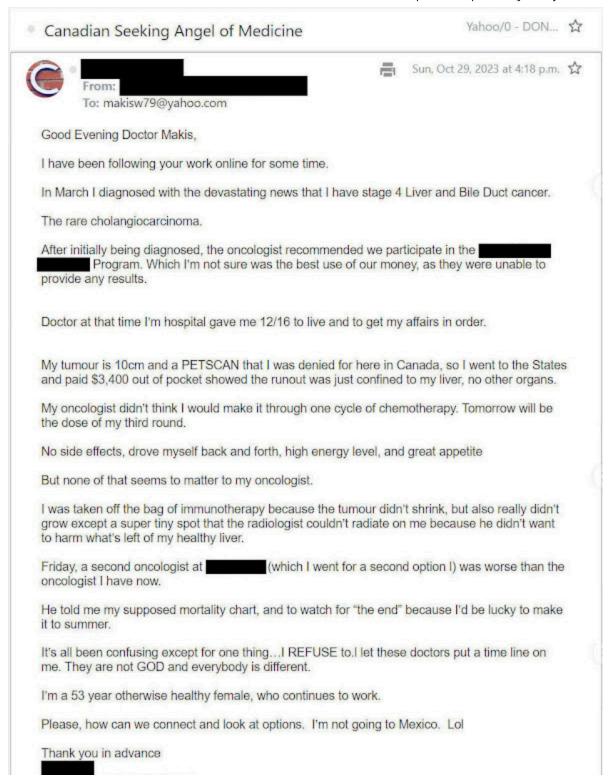

4. Bladder Cancer and Fenbendazole Success Stories

Case 1: February, 2023 (updated)

Condition: Plazamacytoiod Bladder Cancer

July 2022:

I was told from the pathologist report that I had Plazamacytoiod cancer after they removed two tumors from my bladder. I was informed that this type of cancer is very rare and is highly aggressive and that it doesn't respond to chemo or radiation and that I was a candidate for bladder removal. I asked how long I had to live and they said they couldn't tell me for sure maybe a year maybe 6 months they didn't know how it was going to react. The it was between me and God!!

I walked out with my death sentence in my hand on the papers they gave me of the report an letter from the Dr. It was a difficult time, but I have been in recovery from alcoholism an drug addict for 10 years as of the 2nd of April 2022, this was on April 22nd 2022. I refused to accept it I thought that there must be something I could do I prayed to God for direction!

I thought about contacting MD Anderson and donate my body to them for trials they wanted money up front!! I post my condition on face book so my friends would know, I begin to get calls and text about people using Fenbenzadole found in Dog Dewormer so I googled it and found it.

I started taking Fenben last part of April 2022, and it is July 19th now an I'm still taking it. I quit my job came back to Oklahoma and contact OU Cancer hospital. I went July 15th an had CT's an scans done to see what the cancer was doing an how it had spread. The Dr. came in and said he couldn't see any cancer anywhere in my body that had spread and that he couldn't see any cancer anywhere else or any Tumors or cancer in my Bladder!!!

I take Fenbenzadole every day I have changed my diet I eat only fish an chicken no meat with blood in it, I drink hot lemon juice once a day I eat all kinds of berries an fruits, take vitamins an I believe that that God has healed me through this medicine an I pray that you don't give up any do what you must if it healed me then maybe it can heal you too.

Update - February 2023:

Yesterday I received my PET scan report. No signs of any METASTATIC DISEASE ANYWHERE! MRI of my brain was NORMAL, NO SIGNS OF CANCER OR TUMORS ANYWHERE!! These factors prove that FENBENZADOLE AND TURMERIC CURCUMIN AND CHANGES IN MY DIET HAVE KILLED THIS RARE AND HIGHLY AGGRESSIVE CANCER WITH KNOW KNOWN CURE ALONG WITH FAITH IN A GOD THAN CAN PERFORM MIRACLES AND STUN THE MEDICAL PEOPLE WHO ARE IN DENIAL ABOUT THIS DRUG!! NOW must continue to follow this path and make the changes to keep cancer free and use Fenbenzadole as I must. Thank you and never give up !!!

Listen here for an interview with Earnest: Earnest Best was Given the Death Sentence and He

Didn't Take It.

Case 2: December, 2021

From high grade, urothelial carcinoma to no evidence of disease (NED) in less than a year – thanks to fenbendazole! I was diagnosed late 2021 with tumors the size of my thumb growing on the inside of my uterus. The tumor was removed as soon as possible with several immunotherapy BCG treatments that followed (delivers immunotherapy drugs directly to your bladder through a catheter).

5. Cervical Cancer

Case 1: October 2024 and November 2024 Update

November 2024 - Case study from Dr William Makis (X/Twitter):

IVERMECTIN & FENBENDAZOLE Testimonial - 50s year old Stage 4 Cervical Cancer patient - CA125 drops 46% in 2 months on high dose protocol!

50s year old Stage 4 Cervical Cancer metastatic to liver patient (USA)

We started a Protocol early Sep.2024: Ivermectin 2mg/kg/day (split over 2 doses)
Fenbendazole 2000mg/day (split over 2 doses) Continue ongoing Tivdak (Tisotumab vedotin)
(there was no improvement in CA125 on it so far)

(we switched Fenbendazole brands after a few weeks, when CA125 hit 99.1) Results: 46% drop in CA125 in 1.5 months!

The picture of the CA125 trend is worth a thousand words!

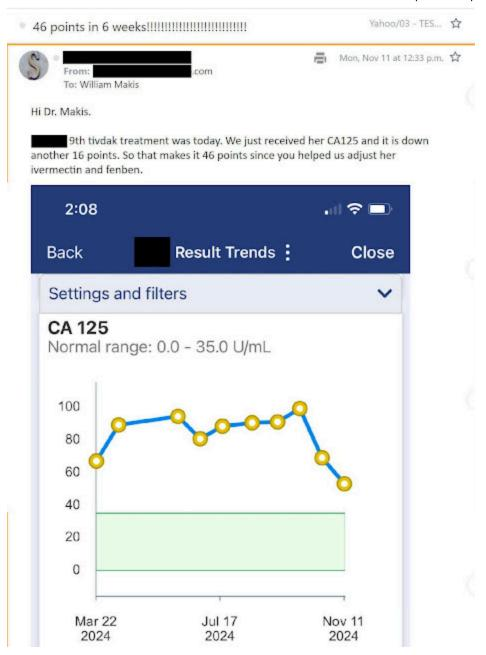

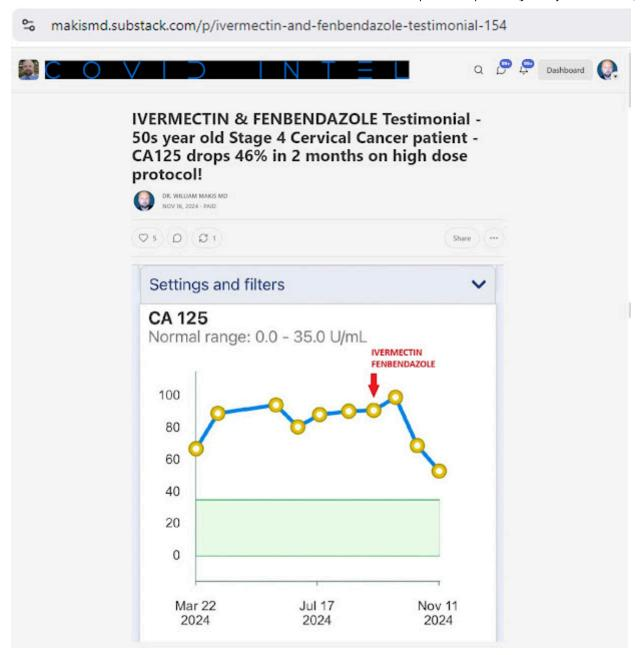

October 2024 - Case study from Dr William Makis (X/Twitter):

IVERMECTIN & FENBENDAZOLE TESTIMONIAL - Stage 4 Cervical Cancer patient sees first dramatic drop in blood cancer markers after a few weeks of adjusting Ivermectin & Fenbendazole doses!

We started a High Dose Ivermectin/Fenbendazole Protocol beginning of September and after 4 weeks the CA125 value hadn't changed, it had gone from 91U/mL to 99.2U/mL which I considered stable but a little bit stubborn.

We were a bit slow getting the Ivermectin up, so I increased it by 30% increments to +100%.

We also switched up and mixed the Fenbendazole Brands! And the next CA125 dropped by 30% for the first time!

In just 3 weeks! You have to be able to adapt and fine-tune. Ivermectin really does work at higher doses. But sometimes it's not easy to get there. And for Fenbendazole, you CANNOT be married to a brand. Mix things up. If you feel a brand is not working, add a completely different brand! DON'T BE AFRAID TO CHANGE BRANDS! That's the lesson here. Be flexible.

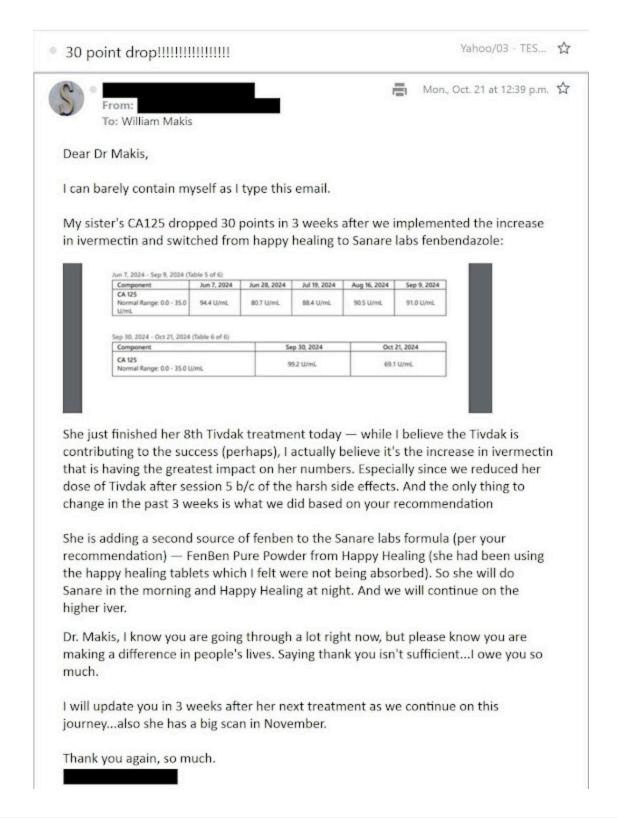

"Switched from Happy Healing to Sanare Lab Fenbendazole"

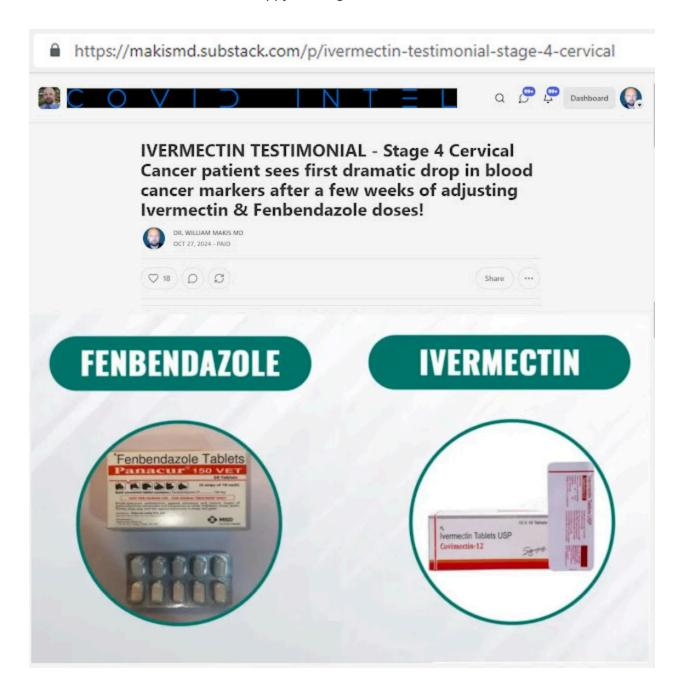

6. Colorectal Cancer

Case 9: December 2024 - 84 yr old Colon Cancer patient

Dr William Makis shared on X/Twitter:

"IVERMECTIN and FENBENDAZOLE Testimonial - 84 year old Colon Cancer patient from Argentina "essentially on his deathbed" sees significant improvement with low doses!"

"I am from Argentina...My father is very ill; he is bedridden and weak at 84 years old, and he

may have colon cancer. He has received the COVID Vaccine five times" (Turbo Cancer?)

"Refuses to go to the hospital because he is so weak and is essentially on his deathbed."

"I gave him 500mg of Fenbendazole once, along with a very low dose of 12mg of Ivermectin, and he showed significant improvement"

"Please continue your important work; you are making a difference"

"I am sharing this because it is a reminder that even in the most dire situations, you can have a significant impact on someone's quality of life! Don't underestimate the impact that Ivermectin and Fenbendazole can have, even in the short term."

From: Subject: Date: December 11, 2024 at To:

Hi

We appreciate your good intentions with getting Dad alternative care. However, we discussed this and the two medications with his team and they were highly concerned about the side effects. One of them is actually supposed to be for animals (not humans) and the other they feel would likely lead to death as the side effects would be too harsh for him. His consent form says to discuss with your doctor first so we did and do not feel like this is a

His consent form says to discuss with your doctor first so we did and do not feel like this is a good plan of action.

Again, we appreciate your concern and thoughtfulness but this isn't a course we feel is in dad's best interest.

Sent from my iPhone

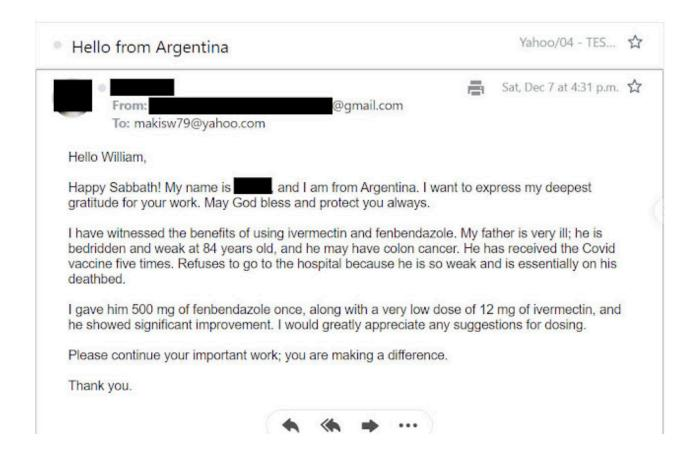

Case 8: October 2024 - Stage 4 Colorectal Cancer with liver metastases

Another success case study from Dr William Makis (X/Twitter):

IVERMECTIN & FENBENDAZOLE Testimonial in Stage 4 Colorectal Cancer with liver metastases - Patient in his 60s - dropping CEA and chemo side effects disappear completely!

Sometimes a patient is taking chemotherapy when I get consulted for assistance. So when I suggest a high dose Ivermectin and Fenbendazole Protocol, it comes with two confident predictions:

- 1 You'll have a better outcome than chemo alone
- 2 You'll have less chemo side effects

Sometimes cancer patients give me a look. It's that "are you sure?" Look. And I just smile. Because I get to see testimonials like this. And I absolutely love seeing it! And yes, within a month we had the CEA levels dropping like a rock too...

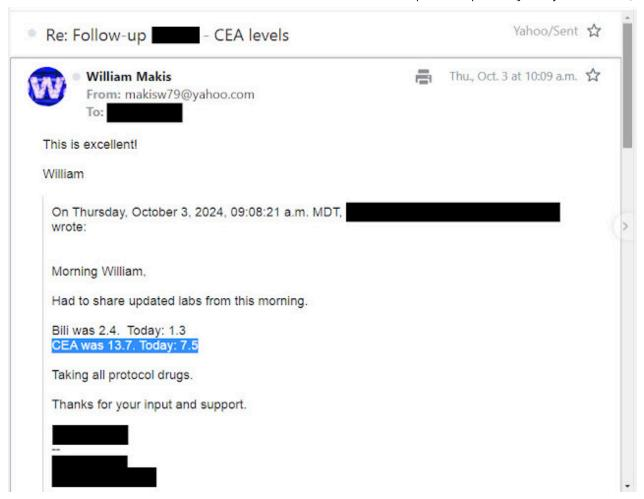

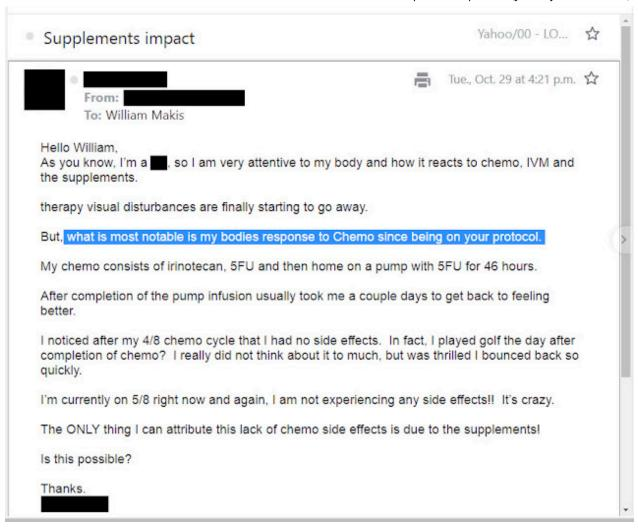

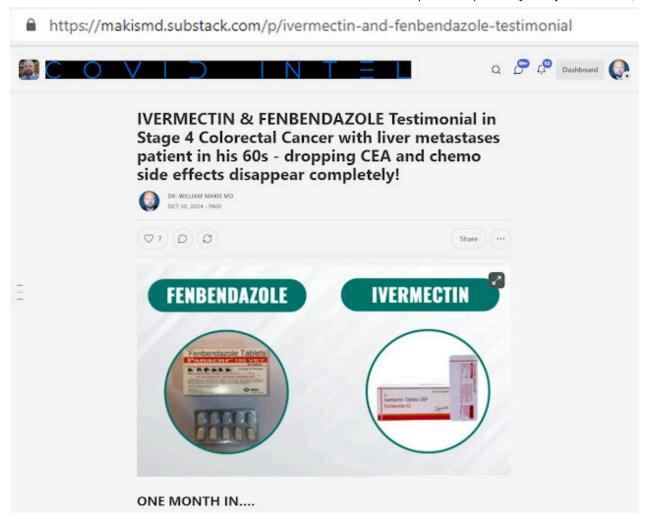

Case 7: August 2024

William David Krawsczyn shared on a Facebook Group:

I was diagnosed 9 years ago with stage 4 colon cancer! Colon, liver, lymph nodes! 44 chemotherapy treatments, 6 surgeries, 3 recurrences of cancer! I have taken fenbendazole and ivermectin off and on during **last 9 years**! Now have a recurrence of cancer and need to know dosage (ml.'s orally) of each and frequency! I have oral goat dewormer (fenbendazole) and injectable cattle dewormer (ivermectin)! Need to know how much of each to take orally and frequency??

Case 6: October 2024

Another success case study from Dr William Makis (X/Twitter)

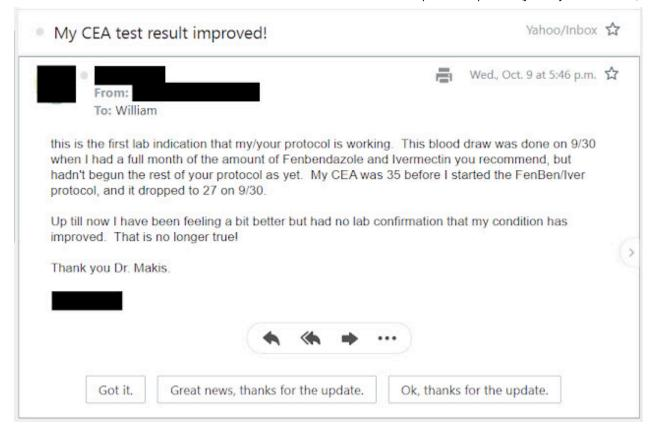

Case 1: February, 2023

Praise report: His colonoscopy (her husband) is done and the doctor said not even 1 polyp! He said he won't need to see him for 3 years. we feel beyond blessed and will continue the low dose maintenance fenben protocol. I just want to express how grateful I am to have found this group (and all the amazing support that comes along with it! You are all amazing and in my daily prayers!

Case 2: January, 2023

Success story! My husband had stage IV colon cancer detected from first colonoscopy at age 50. He is a very disciplined ex- Marine and once he wrapped his head around the fact that he had cancer and his health was in his control he HIT IT as hard as he could from all angles and it has thus far worked!

He is NED 8 months after initial diagnosis. I have snippets of what he did to get to NED from stage IV colon cancer. We continue to change the protocols as we learn from everyone, as well as other sources. Best wishes to everyone!

Case 3: August, 2022

I was diagnosed on the 13th sept 2018 with inoperable carcinoma colon cancer. Wild type KRAS but BRAF mutated. Positive for CDX2 CK20 Negative CK7.

I was give a bleak 12-18 months with the hope of making it through Christmas 2018. I was offered palliative chemotherapy for end of life pain management, but decided to start taking a number of alternative methods alongside the palliative chemotherapy and continued to take until I finally reached remission.

What I took to get to remission after palliative chemo was all on offer (palliative chemo finished on the 25th March 2019).

Scott Davis protocol -

- − 2000 mg cbd oil 4 capsules (18-20 drops) x a day
- THC oil 4 capsules (18-20 drops) x a day (feco 1:1 mct) 65-75% thc. \checkmark I do this at 08:00-12:00 16:00 20:00
- Milk thistle twice a day. (2000mg)
- Vitamin d3 twice a day. (4000iu)
 Curcumin twice a day. (4000mg)
- Vitamin c once a day. (1000mg)
- Vitamin b12 once a day
- Cod liver oil.
- Vitamin e once a day 💊
- Berbine. (1000mg) x 2
- B17 apricot seeds. (22 mg) x 4 🂊 Aspirin (1/2) a day 💊

I reduced my sugar and dairy intake as much as possible and tried to eat a healthy plant based diet with the occasional bit of chicken or turkey. I also drink 5 cups of green tea a day and added berbine (1000mg x 2 a day) and added turkey tail mushrooms and lions mane mushrooms.

After remaining stable and contained from January 2019 for over 12 months I finally got the PET scan results I'd dreamed of. "no active cancer". (February 2020.) CT scan in August 2020 continued to show improvement and only shows scare tissue where the inoperable Tumour once was.

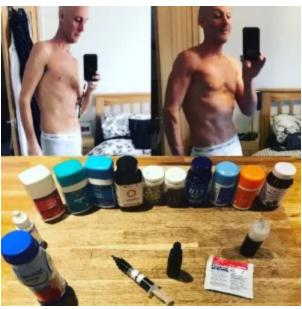

Case 4: August, 2022

Hi everybody. I just wanted to share my story with you. On June 11, 2021 I was diagnosed with stage 4 colon cancer with multiple Mets to the liver ... I am labeled, "incurable ". When I had a colonoscopy, they couldn't get the camera past a certain point because the cancer was so thick. 2 months later I had a couple of blockages and had a colon resection done. At this point the cancer took me from 210 pounds down to 165 pounds. I was so scared that I was on my way out. I started the Joe Tippens protocol at this time. Fast forward to today, and the cancer is gone from my colon and we are focusing on the liver. My blood test have come back perfect the last 4 blood test. My oncologist is so excited that he order a CT scan in a couple of weeks. The first photo is when I felt I was on my way out. It's still hard to see myself like that. The second photo is a couple of weeks old of me camping in the mountains. I really feel that Joe Tippens protocol helped save my life. I'm so thankful for being here and I'm blessed to have each day. Thank you for listening.

Case 5: July, 2022

Positive Results!

My wife was diagnosed with stage 4 Colon Cancer on 3/15/22 just 4 months ago. Mets to base of skull, adrenal glands. Before she had terrible pain at the base of her skull and was on Endone and other pain killers. We found out about Joe Tippens story and started Fenbendazole immediately at 222mg twice a day and then gathered other supplements. 5 days after Fenben her pain was gone. We watched Joes videos and also came across Jane McLelland's Book "how to starve cancer". From that we enrolled in her online course to gain better insights and from there we got in touch with the Care Oncology Clinic.

My wife has had only 5 chemo sessions and 1 cycle of treatment radiation over 10 days for

10mins each

Today her Cancer is all but GONE!! in just 4 months. She was given between 6 months and 2 yrs to live and is now basically NED. We would 1st like to thank The Lord Jesus Christ our healing Saviour, Joe for having the guts to try something which and face the ridicule of the public and the medical profession. We would like to thank Jane for her tenacity in overcoming her own battle but much more in researching and publishing the info so that the avg person can understand and beat this insidious disease. Also we are very grateful and would like to thanks the Care Oncology Clinic in UK for their help in refining our protocol for My wife's particular type of cancer.

Also our Surgeon who put in a stoma called today and will now reverse the operation to remove her colostomy bag as the tumour is all but gone.

We are aware that it's possible the Cancer may return but it's now like treating a chronic disease such as diabetes rather than a death sentence. With regular blood tests and scans we can now stay on top of this instead of being a slave to it.

Below is a copy of her results with names and places cut out. If you have been told that Cancer is a death sentence don't believe it as there is hope. You just have to get the right info.

Date: 20/07/2022

F18-FDG PET-CT SCAN

Metastatic colorectal adenocarcinoma. Assessment of disease.

Patient consultation. PET and non-diagnostic AC AL CT were acquired from skull vertex to knees 60 minutes after I.V administration of 186MBq F-18 FDG. BSL was 4.9mmol/L. Diagnostic contrast enhanced CT HCAP.

Findings

Comparison with 15/03/2022

There is no significant residual abnormal FDG uptake above physiological background in the previously seen intensely FDG avid inflitrative metastatic disease throughout the left occipital condyle, clivus and basiocciput. The left neck lymph nodes have resolved. No intracranial mass. Grey-white matter differentiation and cerebral contrast enhancement is normal.

The left thoracic inlet lymph node has resolved. The posterior mediastinal and retrocrural lymph nodes have resolved. Lungs are clear. No effusion.

The abdominopolvic nodal disease has also resolved, (less than 4 mm in short axis on CT and non-avid). No new lymphadenopathy. The sigmoid the tumour shows residual mild wall thickening on CT and mild FDG uptake, significantly regressed from the previous intense FDG uptake. No evidence of liver metastasis noting several simple cysts which are unchanged. Background diffuse liver steatosis is also noted. There is no omentoperitoneal disease evident. The other abdominal viscera are " Authorized by Dr Dalveer Singh

satisfactory. No free fluid.

Musculoskeletal

Diffuse reactive marrow uptake is noted.

The metastatic nodal and skull base disease shows a complete metabolic response to therapy when compared to 15/03/2022. A near-complete metabolic response to the sigmoid primary tumour, now showing only mild wall thickening on CT and low level uptake. No new metastasis.

Read More about Colorectal Cancer in Colon Cancer: Types, Risk Factors, Symptoms, Diagnosis, Staging and Treatment.

7. Esophageal and Stomach Cancer

Case 1: September 2024

According to Dr William Makis (source):

Patient: 93 year old man with esophageal cancer (distal esophagus), sent home on hospice to die. Her dad took 3ml (300mg) of Safeguard (Merck) Fenbendazole once a day, 3 days on 4 days off, from July 30, 2023 until Oct. 10, 2023 when he was declared cancer free on follow-up scans. That's 2.5 months on what would be considered a fairly low dose of Fenbendazole. The liquid may absorb better than pills or powder.

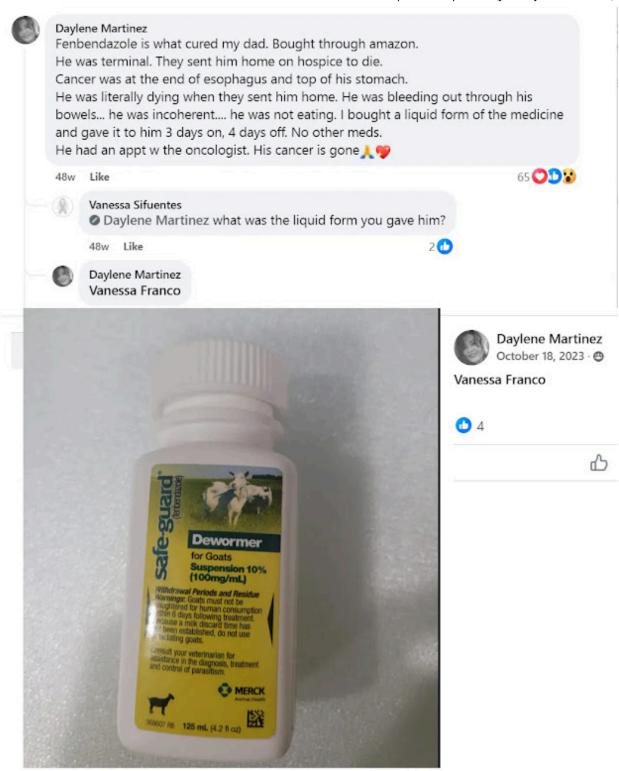

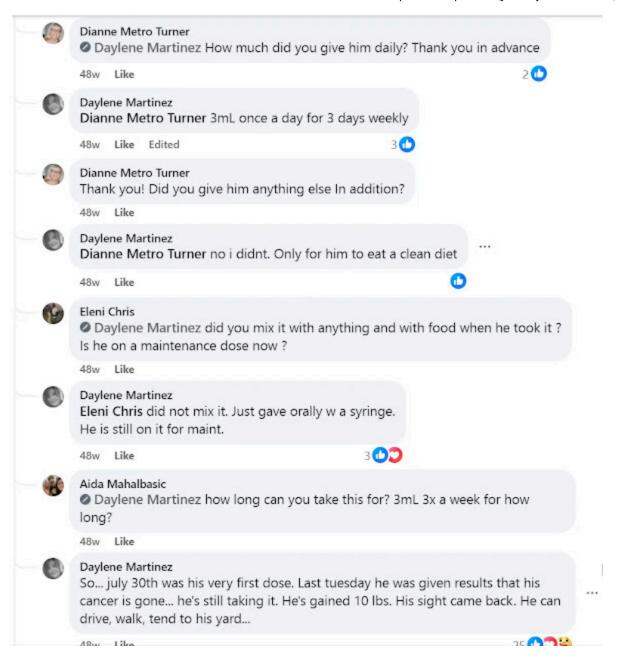

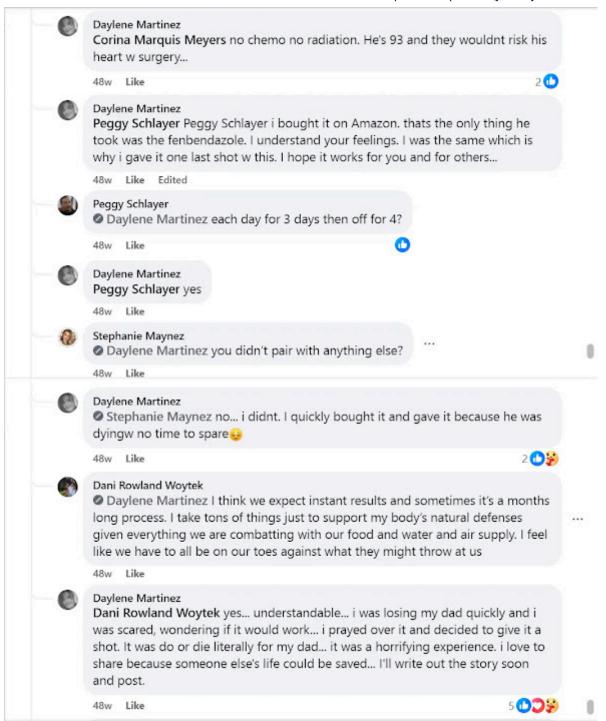

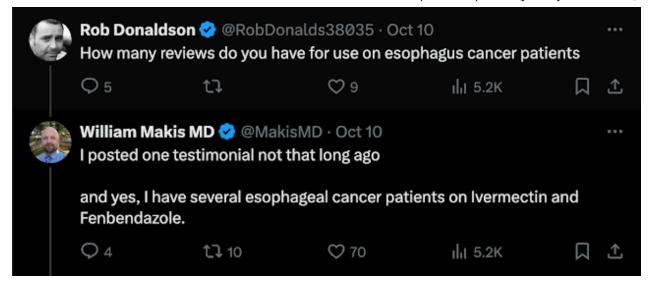

Source: Dr William Makis (X/Twitter)

8. Fatty Tumor

Case 1: November 2024

Case sharing by Steven Niti (X/Twitter):

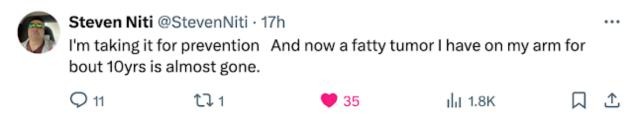

I'm taking it for prevention And now a fatty tumor I have on my arm for bout 10yrs is almost gone.

9. Gastric (Stomach) Cancer: Fenbendazole and Ivermectin

Case 2: December 2024

Dr William Makis shared on X/Twitter:

IVERMECTIN and FENBENDAZOLE Testimonial - 60s year old California man with Stage 2 Gastric Cancer improves significantly on PET/CT after 2 months! (no chemo, no immunotherapy, no radiation).

60s year old California man was diagnosed with Stage 2 Gastric (Gastro-Esophageal Junction) Adenocarcinoma on July 31, 2024.

Started Ivermectin early August 2024 (36mg bid)

He had a staging PET/CT Scan late Aug.2024 which showed a metastatic lymph node, and he then started 444mg Fenbendazole.

I became involved and suggested higher doses:

96mg Ivermectin and 888mg Fenbendazole

RESULTS: PET/CT Aug.23 compared to PET/CT Oct.24, showed:

Primary GE Junction tumor SUV 20.5 decrease to 15.6, similar size

Metastatic lymph node SUV 21.1 decrease to 15.9, similar size

We don't often get to see the effects of high dose Ivermectin and Fenbendazole on tumors, with metabolic imaging via PET/CT.

In this case, we see two tumors with a 25% drop in metabolic activity in 2 months.

On a CT scan, the lesions would look stable but metabolic information tells us 25% of the tumor has been killed off. It takes a bit longer for the body to start clearing the dead cancer cells. Once again, this patient had no chemo, no immunotherapy, no radiation, no conventional Oncology treatment of any kind. Only Ivermectin and Fenbendazole, both well tolerated.

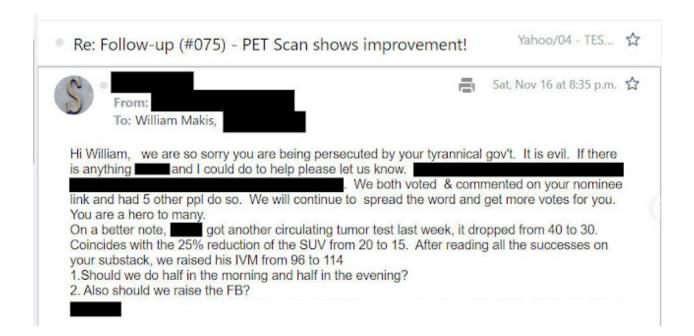

On Sat, Oct 26, 2024 at 3:16 PM William Makis <makisw79@yahoo.com> wrote:

PET scan:

GE Junction mass same size, SUV 15.6 down from 20.5 Peripancreatic LN same size, SUV 15.9 down from 21.1 No new lesions

Overall, the tumors are showing 25% decrease in metabolism, which means 25% of the tumor has either died or gone inactive compared to last time.

You're on the right track.

William

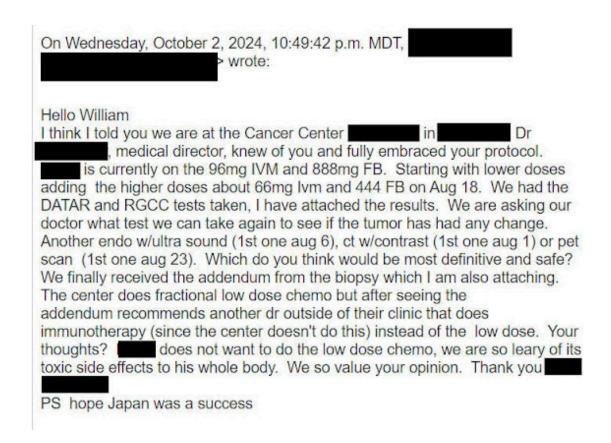

Case 1: November 2024

Sam shared on X/Twitter:

Quick appreciation post for Dr Makis a month ago I wasn't making Xmas now thanks to his high dos ivermectin/ fenbenazol protocols I've put on 6kg this month and feel like I'm back winning the fight against stage 4 gastric cancer.

10. Head and Neck Cancer, Fenbendazole and Ivermectin

According to Dr William Makis (X/Twitter):

IVERMECTIN & FENBEDAZOI F Head & Neck SCC Cancer testimonial

For those who proceed with conventional chemotherapy or radiation therapy - you should know that you will get much better results combining with Ivermectin & Fenben. The results will often surprise the Oncologist!

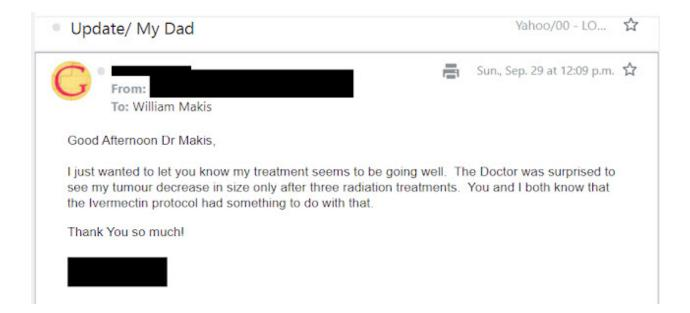

11. Kidney Cancer Case Series (7 cases)

Case 1,2 and 3: Three patients with different primary kidney related tumors demonstrated complete response (CR) after receiving FenBendaZole (FBZ) therapy.

Despite multiple anecdotal stories and news outlet reports for its efficacy in treating metastatic cancer, the clinical literature behind utilizing FBZ (fenbendazole) as a potential antineoplastic agent remains nonexistent. Existing scientific studies have primarily studied its mechanism of action through the use of animal models. In a study published in Clin Oncol Case Rep (2020), researchers from Stanford describe three cases where patients achieved **complete responses**, including two who experienced progression after multiple lines of therapy, when FBZ was used alone or in combination with standard therapies.

In summary, three patients with different primary genitourinary tumors who demonstrated complete response after receiving FBZ therapy. This raises the question of how effective FBZ can be as an anti-oncogenic agent and merits further investigation.

According to the authors:

Prior studies have demonstrated cancer response to immune checkpoint inhibitors such as nivolumab as a third-line agent in mRCC (metastatic renal cell carcinoma). The duration of therapy was often much longer requiring a median therapy duration of 6 months with 24% overall response rate in third-line treatment. It is possible that our first patient with mRCC would have achieved a significant response to nivolumab alone without FBZ. However, given the complete radiologic response on only 1 month of immune checkpoint inhibitor therapy, it also seems likely that FBZ played a notable role in inducing remission. This is supported by the fact that our patient has remained in extended remission while only on FBZ for nearly a year without further administration of immune checkpoint inhibitor therapy.

Case 4: July, 2022

Husband diagnosed 7/19/21

Stage 4 Metastatic Clear Cell Renal Carcinoma (aka Kidney cancer).

Surgery 8/2/21 left radical nephrectomy with complications and have colostomy

9/2/21 Start Opdivo

10/2021 colostomy reversal

11/2021 land in ER with sepsis (unknown origin) and have surgery

11/2021 Start Yervoy in addition to Opdivo (and FenBen)

11/2021 (just before Thanksgiving), doctor said "let's see if you can make it 5 weeks" when husband asked about prognosis

12/21 Travel to NYC to spend what my husband believes is his last Christmas

1/3/21 ER visit due to lack of lucidity

1/22 Start Cabo (have been off FenBen because of all the hospital visits)

2/4/22 see medical consultant – start FenBen again

5/22 – Cancer is shrinking some totally gone – off nearly all pain meds. Doctor says he's never seen this much progress in such little time.

6/22 – Cancer is still shrinking – off almost every pain med (1 10MG Oxy a day)

7/22 - Cancer still shrinking!! PTL

Not doing anything crazy

Case 5: November, 2021

In the beginning of 2021 I was diagnosed with stage three kidney cancer followed by stomach cancer a few months after.

I did not want to go for any radiation or chemo knowing the adverse effects it will have on my body. I jumped onto a fenbendazole course immediately which I followed for a good 6 months and got the incredible news that I am completely cancer free!

Case 6: December, 2021

In 2016 I was diagnosed with stage 4 cancer in my kidney and abdomen alongside a secondary diagnosis of follicular lymphoma. The Oncologist predicted that if I am lucky I will have 6 months left to spare.

I declined any medical help that came my way and decided with dedication and faith to take the natural path to healing from the very beginning of my cancer journey.

It has been a challenging journey for me the last year and I thought I might not make it at one point. But, then, everything started to change and my symptoms were fading slowly but surely from using various methods and eventually ended up taking fenbendazole and following the protocol religiously. I started off on a dose of 150mg and kept on increasing it from there over a period of four months. I showed symptoms when I hit the 600mg dosage and was very concerned that it might not be the best approach and even though I kept on increasing the dose over a reasonable amount of time and took a break off of it for a couple of days before I would continue on it again.

Over the last month the swelling in my face seems to have decreased and I don't experience anymore pain in my eye, and the lymph nodes were busy disappearing up to the point of not being visible anymore. My persistence and belief in the protocol paid off, this is the least I can say!

I still have a long journey to walk, but I am more motivated than ever and I attribute all the success to the use of this protocol and encourage everyone to give it a go! Do not lose hope.

Case 7: Renal Cell Carcinoma (Stage 4) - July 2024

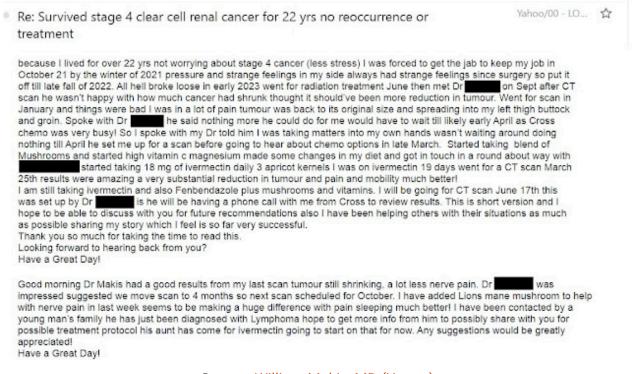

Source: William Makis, MD (X.com)

12. Liver Cancer Success Stories: Fenbendazole

Case 1: September, 2021

I was given less than two years to live in 2020 when I was diagnosed with stage 4 (metastatic) HCC (HepatoCellular Carcinoma) liver cancer. I received radiation directly onto the tumors and went for immunotherapy which did not bring any improvement to my state I was in. My wife and family did research and came across the fenbendazole protocol. I had nothing left to lose, so I decided to give it a try.

Case 2: September, 2021

In 2021 the doctor discovered a tumor growth at the end part of my colon. The test results declared a colon tumor with some small lesions on my liver back then. This was a lot to take in considering the thought of having to go through surgery and a colostomy. I have been a super active person for almost all of my life, taking my vitamins on a daily basis as I start my day – I never thought that something like this could ever happen to me.

After I made peace with what was happening inside my body, I gathered myself and started

seeking for the best possible advice/guidance out there on any alternative approach other than putting my body through all this stress. I managed to start a protocol on: 1mg FECO, RSO oil which I used on the daily, and supplements at night along with some juicing which includes soursop & green tea, 20000mg Vit D, 5000mg Vit C & Vit K, 800mg grape seed extract, 2100mg ashwagandha, 1950mg curcumin with ginger & black pepper, sea cucumber extract, and 2000mg Fenbendazole on a daily basis (½ in the morning; ½ at before bed).

I never told my doctors about this and continued with treatment alongside the use of this protocol. A few months has passed since I started this journey and I received my results again later that year, showing no presence of any tumor. It completely vanished into thin air! After only four chemo treatments the doctor could not comprehend how the cancer just managed to disappear like that, and so quickly too – considering the time period for chemo to work to be proven to take much longer before it actually starts working.

13. Lung Cancer (11 Cases)

Case 11: IVERMECTIN and FENBENDAZOLE Testimonial - Stage 4 Lung Cancer patient in India with metastases to brain, liver and bones, sees dramatic recovery including "complete resolution" of liver & bone mets! (Jan 2025 update)

Case testimonial from Dr William Makis (X/Twitter):

"IVERMECTIN and FENBENDAZOLE Testimonial - Stage 4 Lung Cancer patient in India with metastases to brain, liver and bones, sees dramatic recovery including "complete resolution" of liver & bone mets!

An International story you're going to love!

Adarsh contacted me in early September 2024 about his dying father in India who had Stage 4 Lung Cancer with metastases everywhere including brain, liver, bones.

"doctors has given some months to live".

So I suggested an Ivermectin/Fenbendazole Protocol - something simple, yet powerful:

Ivermectin 1.5mg/kg/day
Fenbendazole 444mg/day (I suggested up to 888mg)

RESULTS:

PET Scan of 27 November, 2024:

- complete metabolic resolution of liver and bone metastases (!)
- decrease in size and number of mediastinal lymph nodes
- decrease in size of brain metastases (!)
- decrease in lung lesion.

There are people who claim Ivermectin and Fenbendazole don't cross the Blood Brain Barrier. Well, they're wrong!"

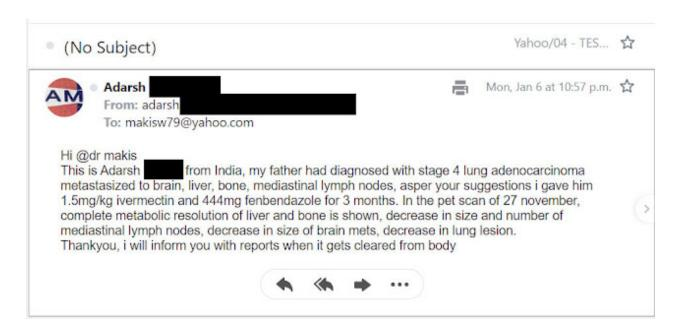

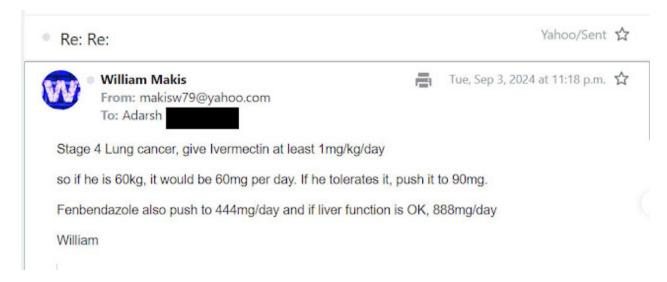

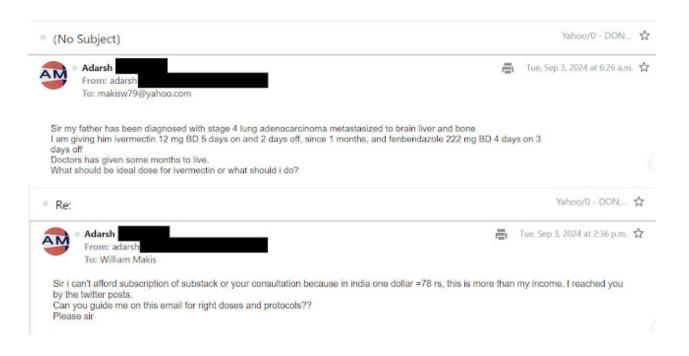

Case 10: IVERMECTIN and FENBENDAZOLE Testimonial - 40s year old California Man with Stage 4 Lung Cancer (Jan 2025 update)

Case testimonial from Dr William Makis (X/Twitter):

"IVERMECTIN and FENBENDAZOLE Testimonial - 40s year old California Man with Stage 4 Lung Cancer (post three Pfizer COVID-19 Vaccines, Turbo Cancer?) sees dramatic improvement in 3 months!

Another wonderful story for you:

40s year old California man (who had three Pfizer COVID-19 mRNA Vaccines), was coughing for months, and was diagnosed with an unexpected Stage 4 Lung Cancer (NSCLC) metastatic to numerous lymph nodes and pleura, with a pleural effusion.

We started an aggressive protocol:

- Ivermectin 1mg/kg/day increasing slowly to 2mg/kg/day (high dose!)
- Fenbendazole 888mg/day
- Oncologist also started Tagrisso (Osimertinib)

3 Months Later:

Primary lung tumor reduced in size from 3cm to 2cm.

Pleural effusion resolved completely (!) Gained 15 pounds of weight from his lowest before he started the protocol. These are very significant improvements!"

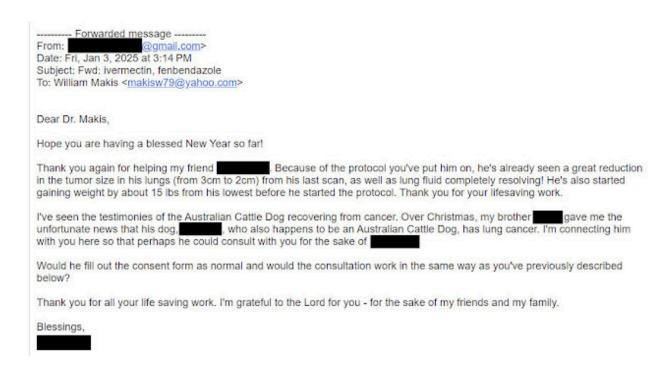

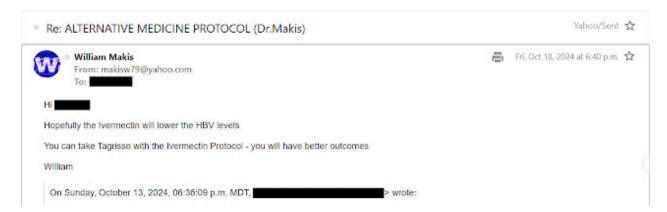

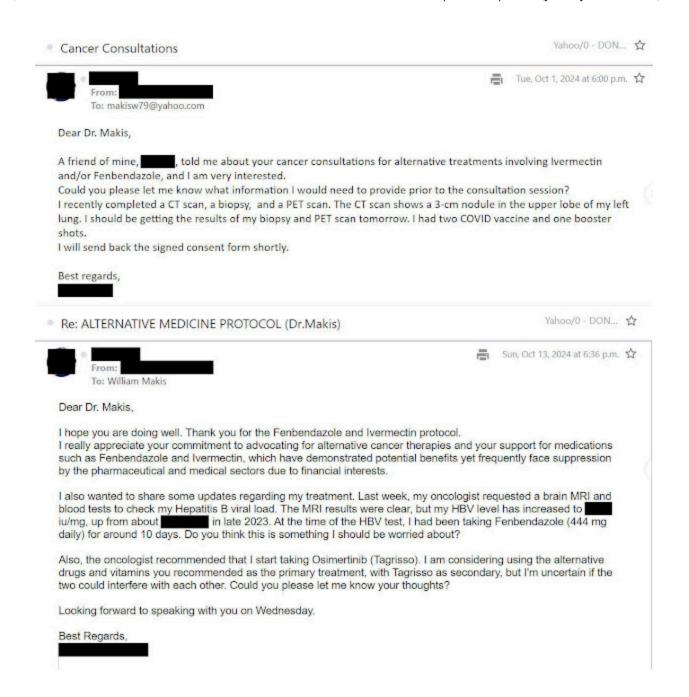

Case 9: November 2024 - Ivermectin and Fenbendazole for stage 4 NSCLC Lung Cancer

Case testimonial from Dr William Makis (X/Twitter):

IVERMECTIN and FENBENDAZOLE Testimonial - 40s year old woman with Stage 4 NSCLC (Non Small Cell Lung Cancer) - dramatic improvement after 3 months!

40s year old Stage 4 Lung Cancer Patient in the UK In August 2024, we started Ivermectin 1mg/kg/day and Fenbendazole 444mg/day 6 days on 1 day off

There were some transient visual effects from Ivermectin to overcome in the first few weeks (see messages) But they went away after a few days!

And less need for strong pain medications! 3 month Follow-up Report:

My Take... It is wonderful to see results like this after only 3 months! Sometimes there are some minor growing pains in the beginning - some transient side effects to overcome (like the visual side effects of ivermectin), but once you overcome them, it's smooth sailing! In this case they lasted about 10 days and then they were gone.

And yes, we did push to get to Ivermectin 2mg/kg/day (substantial dose) and Fenbendazole 888mg/day (moderate dose). Can you imagine a Stage 4 Lung 6cm adrenal metastasis shrinking to 3.6cm and all other lesions shrinking, some disappearing or becoming too small to measure? In just 3 months? Not bad for horse medicine!

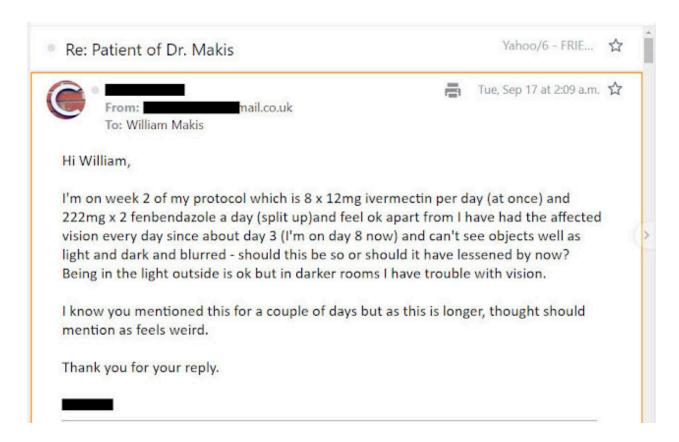

[&]quot;Cancer is stable and all lesions / tumours have shrunk"

[&]quot;biggest shrink of all was the one above adrenal gland which has gone from 6cm to 3.6cm!"

[&]quot;spots on the left lung and liver were so small they were too small to measure"

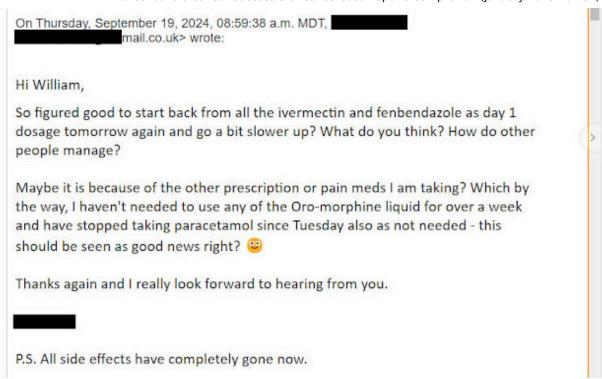

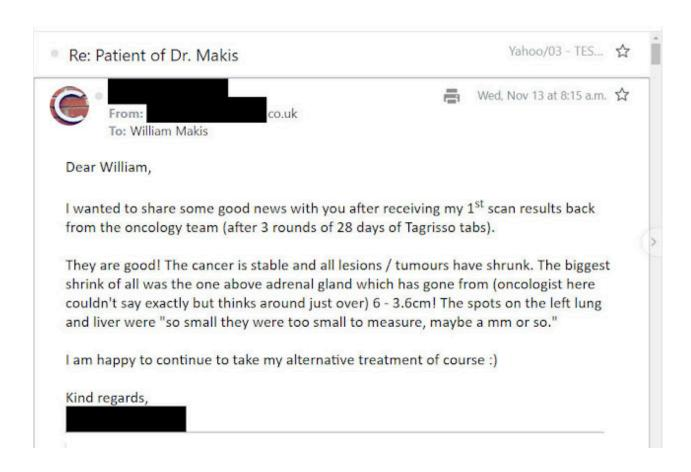

Case 8: November 2024

Case sharing by Gerard Donald (X/Twitter):

I'm not ready to post exact details, but my wife's Stage 4 lung cancer is seemingly going away. Main tumor has gone from 6.4 to 2.6. Lymph spits all but gone. Lower lung spot gone. She has been on a targeted gene therapy drug and is using fenbendazole, curcumin, and Vitamin E.



Gerard Donald @Realbigcity · 14h

I'm not ready to post exact details, but my wife's Stage 4 lung cancer is seemingly going away. Main tumor has gone from 6.4 to 2.6. Lymph spits all but gone. Lower lung spot gone.

She has been on a targeted gene therapy drug and is using fenbendazole, curcumin, and Vitamin E.

Q 7

1] 2

11.1 1.6K

Case 7: October 2024 - Ivermectin and Fenbendazole for stage 4 Lung Cancer

Case testimonial from Dr William Makis (X/Twitter):

One of my cancer patients is a woman in her 70s with Stage 4 Lung Cancer with multiple liver metastases. "Less than 7 weeks after initiating the protocol"

Primary Lung lesion LLL 2.9cm to 2.1cm (28% decrease)

Liver at porta hepatis 5.3cm to 1.6cm (70% decrease)

Right hepatic lobe inferiorly, 2.4cm to 1.0cm (58% decrease)

Right hepatic lobe, 2.1cm to 0.8cm (62% decrease)

"Overall, hepatic metastases appear markedly decreased in size when compared to the previous CT"

"I wholly believe, as does my wife, that the protocol is doing the heavy lifting".

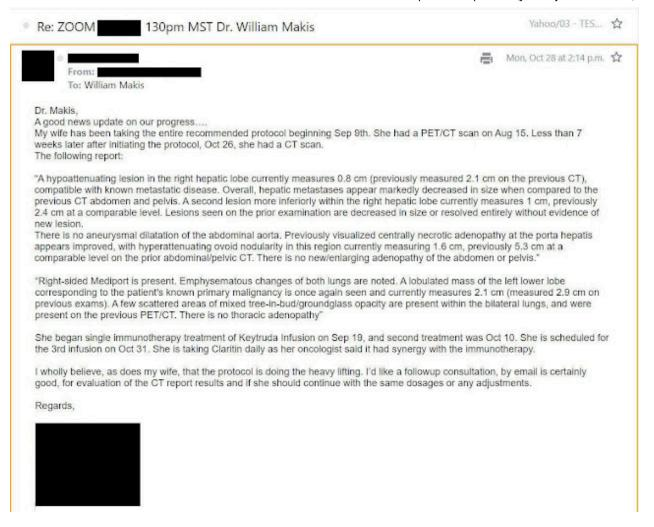

Case 6: September, 2023

Condition: Stage 2 Adenocarcinoma in his upper right lung lobe

In July of 2018, my husband received his first cancer diagnosis. Stage 2 Adenocarcinoma in his upper right lung lobe. Mutations tested. Lobe was removed

July 23, 2018, and he was put on active surveillance, no treatment.

On 11/14/2018, he received his second diagnosis, prostate cancer, adenocarcinoma with metastasis, stage 4, and Gleason score 9. Prostate was removed, followed by 7 weeks of radiation, and put on ADT therapy (Lupron and Xtandi), no chemo. Mutations tested, not favorable, and very aggressive. He is a rare case where cancer didn't show in blood or any scans. To this day, it still doesn't. We can only monitor by symptoms.

He started to progress in symptoms in June of 2022. August of 2022, diagnosed with a 2nd lung cancer, stage 4 adenocarcinoma. Mutation testing repeated, this time, it showed similar

mutations as 1st lung cancer, but also some slightly different ones that led them to believe it was a different cancer.

He began treatment on 01/09/2023. We were not given any hope, and they said mutations were not in his favor and that treatment was highly unlikely to do anything, but they offered it anyways saying it would buy him time. They made it very clear he did not have the mutations they were hoping to see, they were hoping it was a mutation that responds favorably to treatment, and he didnt have those.

It didn't make sense, in 1 sentence they stated it wasn't likely to work, but yet it could buy him time?? It is his journey, and he decided to try. 2 chemo drugs, and I immunotherapy for 4 treatments spaced 3 weeks apart. Then they dropped 1 chemo and said he would stay on double treatment for up to 2 years, then they would drop to just immunotherapy. He stayed on double for 7 treatments. But his body was worn out. They decided 1 more treatment, and if scans looked good, they would drop the other chemo. But he got sick just before the last double treatment was supposed to happen. It has delayed his scan as well. But it is a viral thing, not cancer related, as far as we know.

Let's get to the good stuff though... People started sending me messages, LOTS of people, asking me if I'd heard of the Fenben Protocol. I started getting these messages in August of 2022, right after his biopsy confirmed a new occurrence. To be honest, I ignored the messages until I got 2 in 1 day in November. I decided ok, I'm going to check this out. I joined the group on December 16th, 2022 and I started tearing into the files. And I started researching, and research led me to a medical sight that leaned very favorably in Fenbens direction. We discussed as to whether to bring it up to oncology, but they had made it clear in the beginning that if we choose to do natural, they would not treat him, so we kept our mouths shut.

He started the protocol at the end of February. His scans on 12/22 and 02/23 showed new masses had grown since the scan in July of 22. But by the next scan on 04/06/2023 many of the masses were still present, but stopped growing. But the masses in his pleura (which is what deemed him terminal) were almost gone! Let me note right here, that by this time, his prostate symptom progression stopped, and then the symptoms resolved.

Next scan on 05/30/2023, pleura masses are now unremarkable, and the other scattered masses still haven't grown any.

Next scan on 07/30/2023, pleura isn't even discussed, no remarks! Dr says they can't see anything there at all! And the other masses remain unchanged, no growth! Whether we simply bought him time, or he's healing, we will take it! But our hope is restored. He's not in pain and he's still his ornery self. And we remain grateful to the community for the knowledge and

support.

Case 5: July, 2022

I have stage 4 Adenocarcinoma of the lungs...doctor told me it's not curable. I'm 44 with two teenagers so I don't want to hear that kind of news. Anyway, I was diagnosed in December and by January I received chemotherapy. A friend told me about Fenbendazole and I started it immediately. I am now on chemotherapy, immunotherapy, and Fenbendazole. After 4 treatments...I had a PET Scan....the scan was remarkable. Many subcentimeters nodules resolved, the two large masses are shrinking, no enlarged lymph nodes in the hilar and mediastinal region. No new growth! I'm hoping this is a good sign.

*Using Fenbendazole 220mg day and night, chemo taxol/Carbo, and Keytruda since January.

Plan to start Vitamin E, Milk thistle for liver, and Turmeric/Curcumin this week.

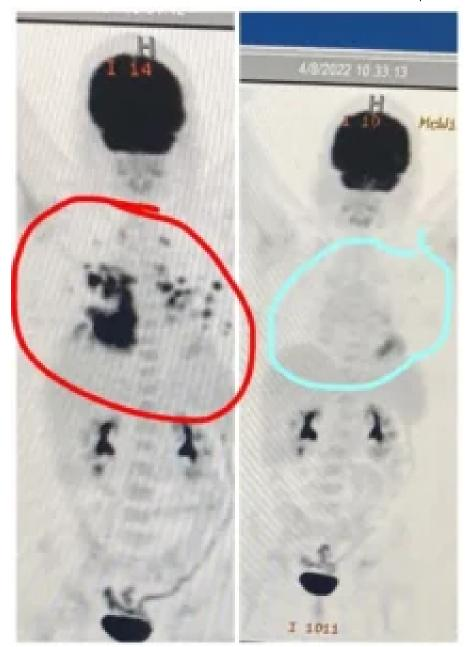

Case 4: July, 2022

They gave my husband 18 months to live in 2019, from having SCLC with no primary tumor. Mets everywhere. He has been doing Joe Tippens protocol before he even started chemo. Chemo didn't work and he is now on Opdivo infusions once a month. We found out he had cancer from 3 fractures on his vertebrae. Went to his brain and that's all gone also. Thank you Joe!! Praise the dear Lord!!

DATE OF EXAM: May 5 2022 10:17AM

AKP 0063 - NM PET/CT SKULL-THIGH SUBQ / ACCESSION # 130564079

PROCEDURE REASON: Malignant neoplasm of unspecified part of unspecified

bronchus or lung (HCC)

Case 3: March, 2022

In 2020, I was diagnosed with stage 4 lung carcinoma. The Oncologist found a big tumor growing on my left lung along with a massive tumor inside my chest cavity so big that it started constricting my heart arteries.

They started me with radiation right away followed by weeks of intensive chemotherapy, and I got so sick that they had to lower the doses and frequency to half of what they originally had me on.

Case 2: November, 2021

About three months ago my wife was diagnosed with metastatic cancer on her lungs and gave her a 3 months prognosis. She had five aggressively growing nodules.

A friend reached out to me about the fenbendazole protocol that she was following at the time. Today my wife came back from a visit to the Oncologist with test results showing a major improvement on the growths – only two small nodules were found! This is truly a miracle and a blessing!

Case 1: Small Cell Lung Cancer (SCLC) with Joe Tippens Cancer Protocol (2017)

Joe Tippens founded the fenbendazole protocol after he was told a story about a scientist at Merck Animal Health that had been performing cancer research on mice. The research included injecting different types of cancers into different mice body parts. The scientists discovered, through trial and error, a product in their canine product line, fenbendazole, that was batting 1.000 in killing these different cancers in the mice. The scientist was later diagnosed with stage 4 brain cancer and was given a grim prognosis of only three months to live. She decided to try the fenbendazole, and after six weeks, showed a clean scan.

Joe Tippens had been initially diagnosed with **small cell lung cancer**. The cancer later spread to his neck, right lung, stomach, liver, bladder, pancreas and tail bone. Like the scientist from Merk Animal Hospital, Joe was told he only had three months to live. In 2017, after hearing the story of the scientist who treated her cancer with a canine drug, Joe decided he was going to do the same. However, in addition to taking the fenbendazole, Joe added his own ingredients

to the regimen (curcumin, CBD oil, and vitamin E), thus creating the Joe Tippens Cancer Protocol.

14. Lymphoma

Case 4: December 2024 - Hodgkin's Lymphoma

Case testimonial from PerilousPeg (X/Twitter):

"Dr Makis, my daughter just beat Hodgkin's lymphoma with these drugs, supplements and a few other lifestyle changes. No chemo. No radiation. I have been telling people who are commenting on her video on TikTok with questions qbout ivermectin and fenbendazole to follow you."

Case 3: December 2024 - Ivermectin and Fenbendazole for Large B-cell Lymphoma

Case testimonial from Dr William Makis (X/Twitter):

IVERMECTIN and FENBENDAZOLE Testimonial - 70s year old patient with Diffuse Large B-Cell Lymphoma - dramatic impact in first two weeks!!

70s year old USA patient recently diagnosed with LYMPHOMA.

We started a high dose Ivermectin and Fenbendazole Protocol

"We visited my husband's oncologist today and my Husband's blood results were the best we've seen them since the beginning of all this."

"He has large B cell lymphoma"

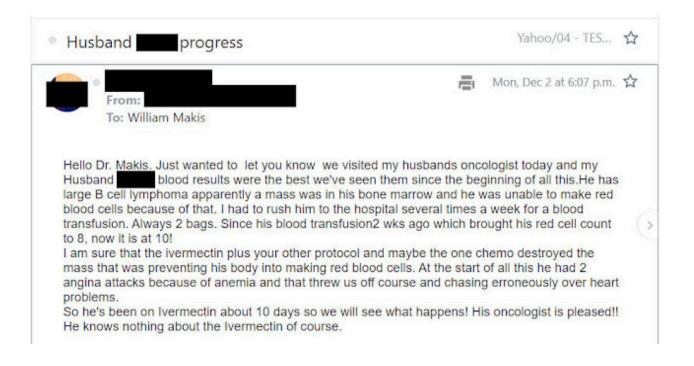

Case 2: April, 2021

In 2020 my cancer returned, low grade lymphoma in the neck and chest. I refused to go on another course of chemotherapy and followed the Fenbendazole protocol instead. I decided not to inform the doctors on the protocol I will be using as they would argue that it is a crazy belief with no proof of success.

It is almost a year later today that I received my second biopsy and PET scan results coming back completely clear from any disease, meaning there were no signs of lymphoma found from the neck lymph node that was removed.

Case 1: December, 2021

My twin sister was diagnosed with stage 2 non-Hodgkin's B-cell double hit lymphoma a few years ago, which is known to be a very aggressive cancer out there. She won the battle, but not so long ago found out that the lymphoma has returned.

As a family we had to weigh the options and see what the next best approach is to this fight against cancer and so her journey started on Fenben. Here is a list of the protocol and other supplements she used and still use today:

- Fenbendazole (222mg for the first few months and the increased the doses to 444mg/double)
- CBD

- Curcumin
- Vitamin E
- Additional supplements (recommended by doctors in Mexico)

After she finished her second round of chemotherapy – the PET scan confirmed that she was cancer free, again, after being on the fenbendazole protocol along with the treatment she has been getting since. She still consumes fenbendazole as a preventative measure to ensure the cancer does not return ever again!

15. Multiple Myeloma

Case 1: January, 2022*

*Update January 2025:

Caroline Schmitz Williams 2

Hi David Tan

These testimonials and those on the Heal Navigator website were actually taken from the Fenbendazole Cancer Support group and users of Happy Healing (The Happy Healing Store) fenbendazole. These websites attribute success to Merck products which is absolutely incorrect. This testimonial was written by me yet credited to some other guy. This is my healing journey and I used Happy Healing products.

Who is William Scarf?

Multiple Myeloma

William Scarf

January, 2022

Condition: Multiple Myeloma

I was diagnosed with borderline active Multiple Myeloma about 5 years ago. As the symptoms got more they wanted to put me on chemotherapy but refused. I eventually got diagnosed with several other diseases like Lyme disease, Morgellons disease, RA, chronic skin conditions, Fibromyalgia, etc. I was in such pain. This is when I decided I had enough and got word of the fenbendazole protocol and decided to give it a go.

As time went by being on this course, I saw improvement with every trip to the doctor. I eventually became more functional and could start returning to my life after being under for a few years.

I then had to relocate due to work and it took me almost a year to find another oncologist to check my results. He was completely amazed after hearing my story and confirmed to me that I fully recovered from Multiple Myeloma. This is a miracle. I told the doctor that I have been using fenbendazole and even the doctor was astonished by my past results, stating that I am in a better condition than ever before!

The doctor still monitors me today on my fenbendazole usage which I take every day to ensure that my M-count does not spike. I am grateful and thankful to be pain free today. This is all thanks to fenbendazole.

Published as a January 2022 case testimonial on Heal Navigator:

"I was diagnosed with borderline active Multiple Myeloma about 5 years ago. As the symptoms got more they wanted to put me on chemotherapy but refused. I eventually got diagnosed with several other diseases like Lyme disease, Morgellons disease, RA, chronic skin conditions, Fibromyalgia, etc. I was in such pain. This is when I decided I had enough and got word of the fenbendazole protocol and decided to give it a go.

As time went by being on this course, I saw improvement with every trip to the doctor. I eventually became more functional and could start returning to my life after being under for a few years.

I then had to relocate due to work and it took me almost a year to find another oncologist to check my results. He was completely amazed after hearing my story and confirmed to me that I fully recovered from Multiple Myeloma. This is a miracle. I told the doctor that I have been using fenbendazole and even the doctor was astonished by my past results, stating that I am in a better condition than ever before!

The doctor still monitors me today on my fenbendazole usage which I take every day to ensure that my M-count does not spike. I am grateful and thankful to be pain free today. This is all thanks to fenbendazole."

16. Oral Cancer

Case 1: February, 2023

Condition: Oral cancer (Squamous cell carcinoma)

I was diagnosed 11/2/2022 with oral cancer on base of lower gums and on 11/5/2022, I start taking:

- Merck brand fenbendazole liquid goat dewormer 3ml a day (also equal 1/2 teaspoon) for 5 days a week.
- Doctor's best brand: curcumin phytosome 500mg for 7 days a week.
- Now brand: ginger root extract 250mg for 7 days a week.

Went to my ENT doctor and he examined and scheduled surgery for 1/27 2023, (still taking fenben all the time) after excision of skin lesion it was sent to pathologist, the result came back – no cancer!!!

Which of the protocol components did you use? Fenbendazole, Curcumin, Other

Other supplements used: Curcumin phytosome 500mg—ginger root extract 250mg

Which conventional treatments did you do? Surgery

17. Ovarian Cancer: Fenbendazole, Mebendazole and Ivermectin

Case 2: Dec 2024

According to Dr William Makis (X/Twitter):

IVERMECTIN & FENBEDAZOLE Testimonial - 40s year old Stage 4 Ovarian Cancer patient declared "CANCER FREE" after 2 months

40s year old Stage 4 Ovarian Cancer patient followed at a large US Cancer Centre (Mayo Clinic), reached out to me in July 2024

Patient was diagnosed in Feb.2024 with Stage 4 Ovarian Cancer (High Grade Serous Carcinoma)

She had 4 cycles of neoadjuvant chemo, then cytoreduction (surgery) June 24, then plan was for 2 additional cycles of chemo.

Post Surgery Cancer Clinic Visit in July 2024: plan was for 2 more chemo cycles - patient then reached out to me after her visit.

CA125 on July 15, 2024 peaked at 86.7 (pre-surgery it was 41.7)

Even though much of the tumor was removed, the CA125 had jumped from 41.7 to 86.7, indicating rapid cancer growth and spread

IVERMECTIN: We started a medium dose Protocol:

- Ivermectin 1mg/kg/day
- Fenbendazole 444mg/day
- Melatonin 100+mg/day

6th cycle of chemo

Two months later she was CANCER FREE.

Do you think the Chemo did it? The same chemo that after 4 cycles resulted in a CA125 of 41.7? And then rapid progression right after surgery? I don't think so.

It was the combination of chemo + IVERMECTIN Protocol.

Now, as of Dec.21, with a CA125 of 16 (in the normal range), she's been CANCER FREE since end of September.

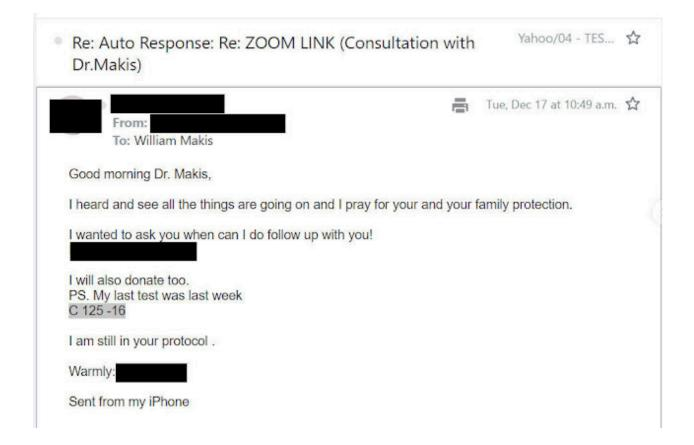

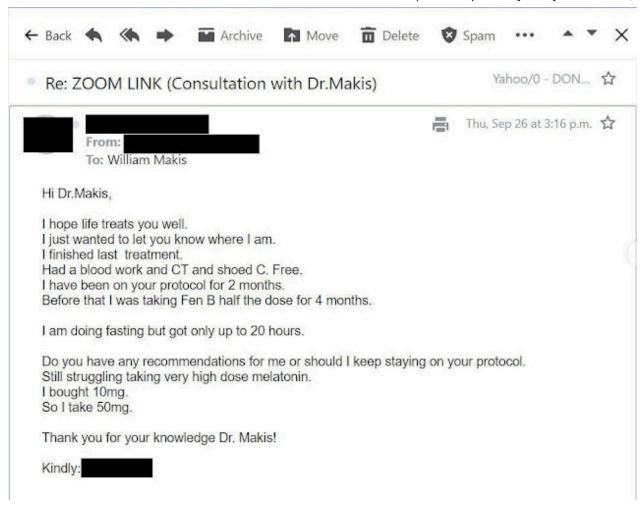

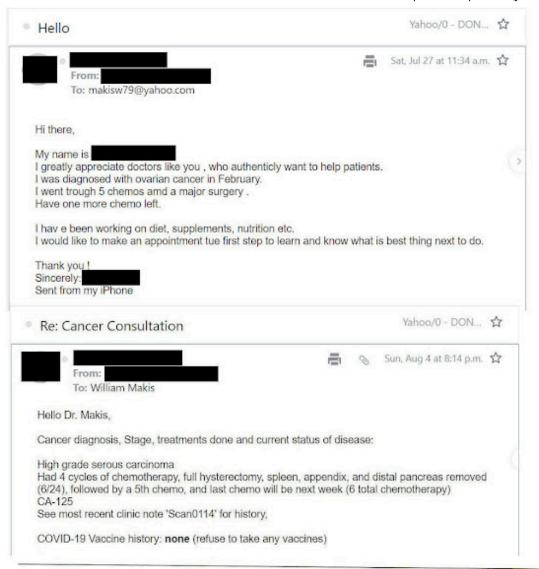

Date Collected: 07/15/2024		Date Received: 07/15/2024		Date Reported: 07/24/2024			Fasting: Yes	
CA 125, Serum (Serial)								
	Test	Current Result and Flag		Previous Result and Date		Units	Reference Interval	
•	Cancer Antigen (CA) 125°1	86.7	High	41.7	05/10/2024	U/mL	0.0-38.1	
		Roche Diagnostics Electrochemiluminescence Immunoassay (ECLIA) Values obtained with different assay methods or kits cannot be used interchangeably. Results cannot be interpreted as absolute evidence of the presence or absence of malignant disease.						

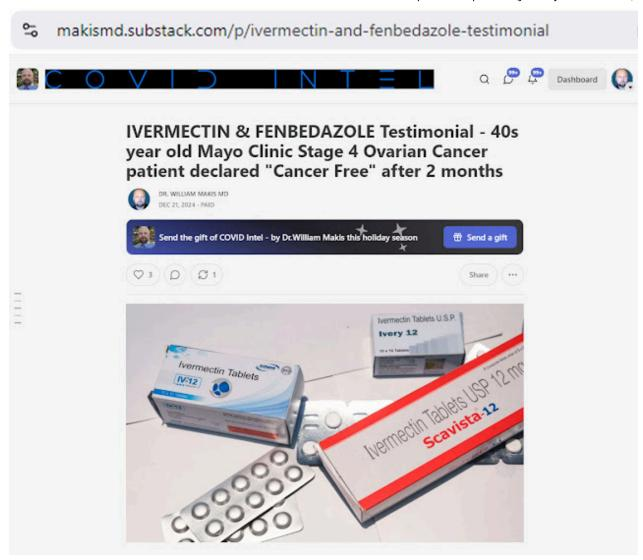

Case 1: October 2024

According to Dr William Makis (X/Twitter):

IVERMECTIN and MEBENDAZOLE Testimonial in a patient with Advanced Ovarian Cancer. 3 weeks of high dose regimen results in CA125 cancer marker drop of 30%!

Ovarian cancer is very responsive to Ivermectin but people forget about Mebendazole (FDA approved version of Fenbendazole). (Hint: combine them)

We hit this cancer hard and have it on the run 3 weeks in!

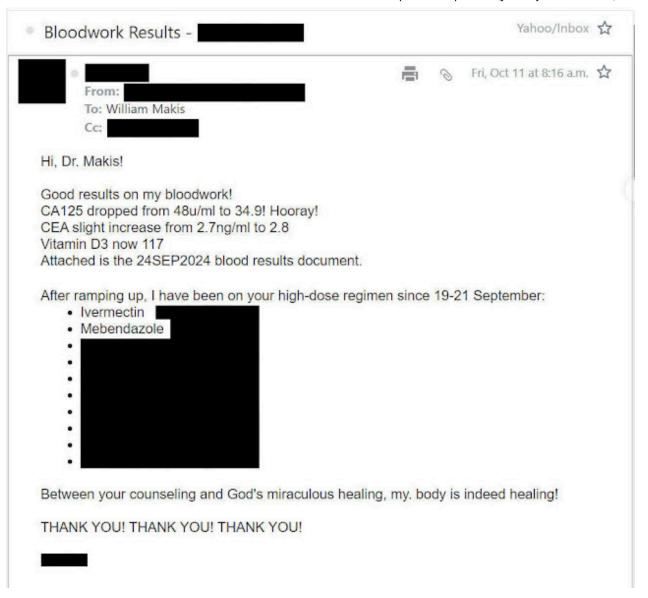

Note: Although technically mebendazole is not the same as fenbendazole, both mebendazole and fenbendazole are part of a larger group of drugs known as benzimidazole*, which are anthelmintic drugs (i.e., drugs that kill parasitic worms).

*The class of drugs known as benzimidazoles includes fenbendazole, mebendazole, albendazole and flubendazole.

Fenbendazole and mebendazole are similar in that they both eliminate parasitic worms, but there is a difference. Mebendazole is approved for human consumption by the FDA, while fenbendazole is only approved for veterinary use and has not been approved for human use.

Mebendazole is the form that is approved for human use while fenbendazole is approved for veterinary use. The main difference is the cost. Mebendazole is expensive ~\$450 per pill (two pills of mebendazole cost just \$4 in the UK.), while fenbendazole is inexpensive ~48 cents per

222 mg free powder dose (Williams, 2019). Albendazole is the form used to treat intestinal parasites in India and these cost 2 cents per pill.

While most of the pre-clinical research uses mebendazole, probably because it is the FDA-approved-for-humans form of fenbendazole, virtually most of the self-treating clinical reports involve the use of fenbendazole.

18. Pancreatic Cancer

Case 9

Dr George Fareed shared on X/Twitter (January 2025):

"Patient with stage 4 pancreatic cancer today txted: Great news. Tumor is much smaller than before. 5.4cm to 3.3 cm. I've gained about 12 lbs. He continued IVM/mebendazole protocol started 10/24 as well as chemo started 11/24."

Case 8: December 2024

Case shared by Dr William Makis (X/Twitter):

IVERMECTIN and FENBENDAZOLE Testimonial - 40s year old man with Stage 4 Pancreatic Cancer post 2x Pfizer mRNA Vaccines, sees 91% drop in CA19-9 in 2 months!

Possible case of Turbo Cancer post 2 Pfizer COVID-19 mRNA Vaccines

40s year old man diagnosed with Pancreatic cancer in 2022 post 2 Pfizer COVID-19 mRNA Vaccines.

Had Whipple procedure, then 12 cycles of chemo and 2 months of radiation.

Treatments ended May 2023.

Recurrence in June 2024 (mass encasing SMA & liver lesions)

Restarted chemo in July 2024 but chemo wasn't working. CA19-9 was skyrocketing.

I was consulted in October 2024. We immediately started high dose Ivermectin (up to

2mg/kg/day) and high dose Fenbendazole (up to 888mg/day)
2 months later: (you can read the email for yourself)

91% drop in CA19-9 cancer blood markers! 28340 to 2699. This is my favorite part, seeing results like this, especially when chemo was failing.

It's worth persevering on high doses of Ivermectin, Fenbendazole or Mebendazole, and i know it isn't always easy. We struggle with this sometimes.

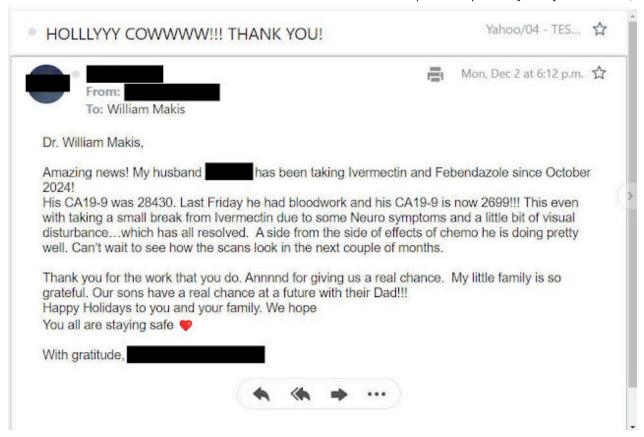

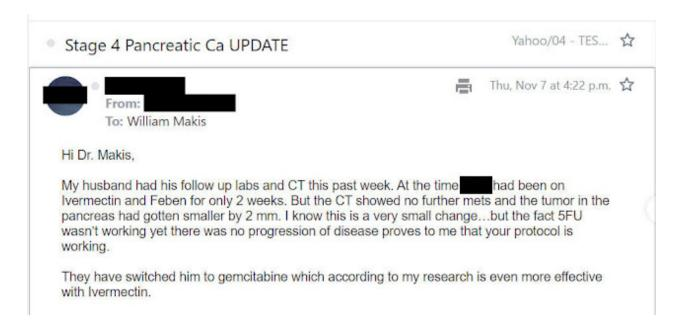

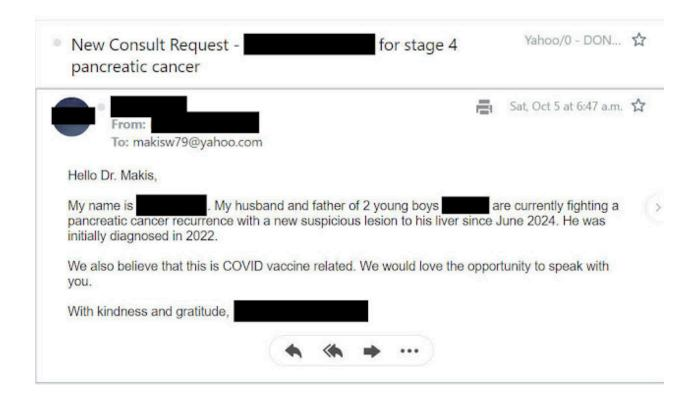

Case 7: November 2024 (Pancreatic Cancer)

Case shared by Dr William Makis (X/Twitter):

IVERMECTIN and FENBENDAZOLE Testimonial - Pancreatic Cancer - CA19-9 drops 1349 to 450 in less than 2 months - loving daughter outsmarts Oncologist!

This is a Pancreatic Cancer patient who didn't respond to first line chemotherapy, the best chemo that the Oncologists had in their arsenal.

Lessons:

Oncologist with his best medical training and best medicine = Pancreatic tumor grows 4.1cm to 4.6cm and CA19-9 rises 880 to 1349

Loving daughter with internet and dog medicine = CA19-9 drops 1349 to 450.

Low doses can work:

12mg Ivermectin (I would have done 60mg)

444mg Fenbendazole 4/7

(I would have done 6/7 or even 888mg)

She still did brilliantly. Work with what you have and don't be afraid. The daughter outsmarted the best Oncologists with their best medicine!

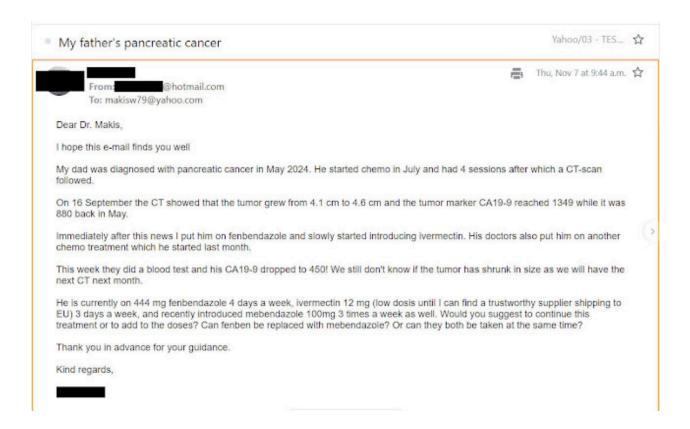

Case 6: November 2024 (Stage 3 Pancreatic Cancer)

Case shared by Dr William Makis (X/Twitter):

IVERMECTIN and FENBENDAZOLE Testimonial - 50s man with Stage 3 Pancreatic Cancer - incredible response to therapy after 8 weeks - 75% drop in CA19-9

75% reduction in blood tumor marker CA19-9 after only 8 weeks of high dose Ivermectin and Fenbendazole is wild! We're certainly on the right track.

75% of cancer cells may be dead, no longer producing tumor markers. Excellent question and lesson point here. Is it problematic that the tumor is not shrinking yet?

That takes a bit longer and is a more involved process. That's why a PET/CT scan would be good here. We could see the metabolic activity of the tumor drop dramatically, suggesting most of the cancer cells are dead, even if the tumor mass hasn't shrunk yet.

Some Oncologists are good at ordering them, some aren't.

It takes time for the body to re-absorb or clear dead tumor cells from a solid mass. The tumor mass could be 75% dead cells and still appear unchanged in size. Eventually the body does get to

mopping it up, though.

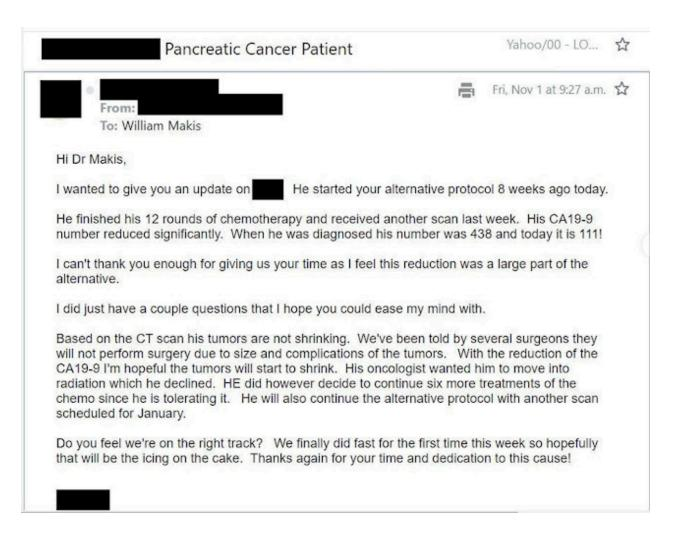

Case 5: October 2024 (Stage 4 pancreatic cancer)

Posted by Dave on X.com:

My dad is still alive today 2.5 years after a terminal stage 4 pancreatic cancer diagnosis thanks to MEBENDAZOLE. His pancreatic tumor has been undetectable for 2 years.

Note: Although technically mebendazole is not the same as fenbendazole, both mebendazole and fenbendazole are part of a larger group of drugs known as benzimidazole*, which are anthelmintic drugs (i.e., drugs that kill parasitic worms).

*The class of drugs known as benzimidazoles includes fenbendazole, mebendazole, albendazole and flubendazole

Fenbendazole and mebendazole are similar in that they both eliminate parasitic worms, but there is a difference. Mebendazole is approved for human consumption by the FDA, while fenbendazole is only approved for veterinary use and has not been approved for human use.

Mebendazole is the form that is approved for human use while fenbendazole is approved for veterinary use. The main difference is the cost. While most of the pre-clinical research uses mebendazole, probably because it is the FDA-approved-for-humans form of fenbendazole, virtually most of the self-treating clinical reports involve the use of fenbendazole.

Case 4: September 2024 (Last update)

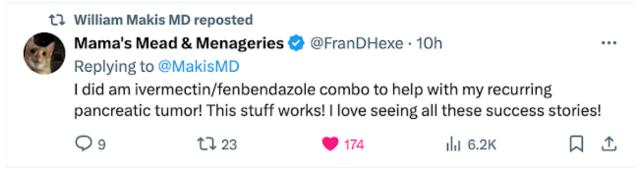

Source: X/Twitter

Case 3: December, 2022

I'm in Remission!! Pancan stage 4 to liver. 5 months JTP 4 months of that 5 with Chemo biweekly. Check out my scan images. (The black areas on 2nd image are my kidneys). I'm getting last chemo infusion today then going on maintenance pills. God Bless Joe Tippens, God, all the prayer warriors. Never give up yall!!

Your welcome to share my story anywhere and everywhere. I feel I was saved so that I can be a testament to the protocol and share it as much as I can.

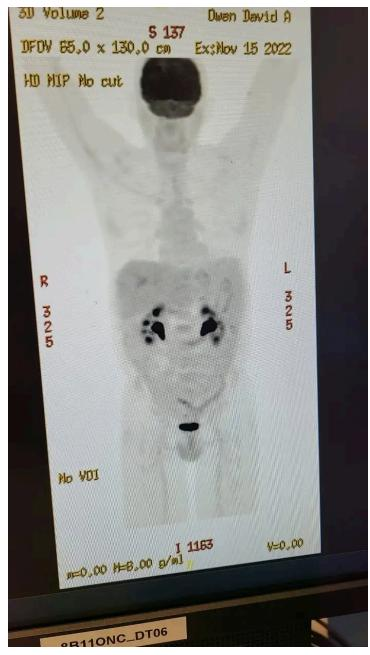

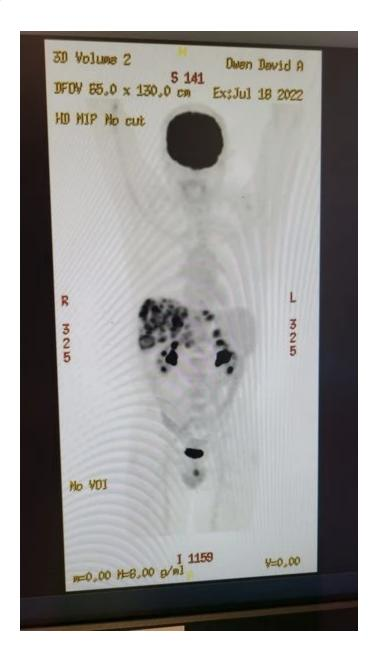

Case 1: June 2024

"My Cancer Story! I was diagnosed with stage 4 pancreatic cancer in August 2023, and without treatment, I had 3-6 months to sort out my affairs.

I began my fenbendazole protocol immediately.

I nearly quit up since my quality of life had deteriorated dramatically. But I started to feel better. Less nausea. I had gained some weight back! Increased energy. My scan in November 2023 indicated that this severe cancer had neither grown or spread. My cancer marker dropped from over 100,000 to 35,000. As of January 2024, my new marker number was 18k!!! My oncologist was just scratching his head, and a family member said he seemed bewildered! And no, I did

not inform him about the fenben."

I was terrified he'd drop me as a patient. I was quite appreciative for fenben and how it has helped me. I was feeling better and stronger. I had scans and bloodwork done in March, and my markers are now down to 6000. And the tumors were shrinking!!! Two weeks after my previous scan. I scanned again, and it returned NED.

My Cancer Story!

I was diagnosed with stage 4 pancreatic cancer in August 2023, and without treatment, I had 3-6 months to sort out my affairs. I began my fenbendazole Protocol immediately. I nearly quit up since my quality of life had deteriorated dramatically. But I started to feel better. Less nausea. I had gained some weight back! Increased energy. My scan in November 2023 indicated that this severe cancer had neither grown or spread. My cancer marker dropped from over 100,000 to 35,000. As of January 2024, my new marker number was 18k!!! My oncologist was just scratching his head, and a family member said he seemed bewildered! And no, I did not inform him about the fenben.

I was terrified he'd drop me as a patient. I was quite appreciative for fenben and how it has helped me. I was feeling better and stronger. I had scans and bloodwork done in March, and my markers are now down to 6000. And the tumors were shrinking!!! Two weeks after my previous scan. I scanned again, and it returned NED.

This was my protocol:

THIS WAS MY PROTOCOL;

- MORNING
- Curcumin (600mg daily)
- Zinc (50mg)
- Milk thistle, As a food supplement, take 15 -30 drops, 2-3 times daily in a little fruit juice or water. 7 days a week
- Serrapeptase (120,00lu)
- Fenbendazole (1000mg of Panacur C is advised to be taken seven days a week. It is recommended that it should be taken with a meal).
- NIGHT
- Curcumin (600mg tablet per day are recommended
 - Berberine (600mg 2-3 times a day)
 - Quercetin (500mg 1/day)
 - Turkey Tail
- Vitamin E (800mg for 7 days a week)
- Fenbendazole (1000mg at night)
- Ivermectin 12mg daily 5/7days a week
- Limit sugar and processed food intake
- Drank green tea often

Morning

- Curcumin (600mg daily)
- Zinc (50mg)
- **Milk thistle,** As a food supplement, take 15 30 drops, 2-3 times daily in a little fruit juice or water. 7 days a week
- Serrapeptase (120,00IU)
- Fenbendazole (1000mg of Panacur C is advised to be taken seven days a week. It is recommended that it should be taken with a meal).

Night

- Curcumin (600mg tablet per day are recommended
- Berberine (600mg 2-3 times a day)
- Quercetin (500mg 1/day)
- Turkey Tail
- Vitamin E (800mg for 7 days a week)
- Fenbendazole (1000mg at night)
- Ivermectin 12mg daily 5/7days a week
- Limit sugar and processed food intake
- Drank green tea often"

The original source of this article is **COVID** Intel.

Case 2: March, 2023

My family member was diagnosed in stage 4 pancreatic cancer in August 2022. She was told it was very aggressive and without treatment she had 3-6 months and to get her affairs in order. She started 220 fenben immediately. She was very ill and hospitalized with sepsis and colitis from eating tainted peanut butter. She lost about 20 pounds. It took 2 months to start chemo, which made her very sick. We almost gave up because her quality of life had declined significantly. But she started feeling better. Less nausea. She has gained weight back! More energy.. Her latest scan showed this aggressive cancer has not grown or spread. Her cancer numbers or markers went from being over 100k down to 35k.

*** UPDATE: As of today, march 2nd, her new marker number is 18k!!) Her oncologist was just scratching his head.. my family member stated he looked confused! And no, she didn't tell him about the fenben. We are afraid he would drop her as a patient. We are so very grateful for fenben and how it's helped her. She is feeling better, stronger, and enjoying her family. I have never posted on here. But I wanted to give you some hope!

UPDATEShe had scans and bloodwork done 2 weeks ago and we got the results today!! She is eating better and gaining weight.. Her markers are now down to 6000. AND THE

TUMORS ARE SHRINKING!!! We are very grateful!!

19. Prostate Cancer

Case 9: December 2024

Case shared by Dr William Makis (X/Twitter):

IVERMECTIN and FENBENDAZOLE Testimonial - 79 year old Canadian man with Stage 4 Prostate Cancer to Lymph nodes - everything is shrinking 4 months later!

79 year old British Columbia, Canada man diagnosed with Prostate Cancer, Gleason 8, "pushing against bladder wall, in lymph nodes, diagnosed late 2022 with a PSA peaking at 19.72.

Completed 28 treatments of radiation.

Was currently on hormone blockers (and Abiraterone) but tumor hasn't shrunk.

Came to me for help and we got to work right away:

We started the following protocol:

- Ivermectin 1mg/kg/day
- Fenbendazole 444mg/day
- Melatonin 120mg/day
- IP6
- Artemisia

RESULTS:

"approaching 4 months on Ivermectin plus the other products"

"the oncologist report is that there is shrinkage in all areas (prostate, bladder wall and lymph nodes. He is not in remission as yet".

The answer to the question is: continue Protocol until remission.

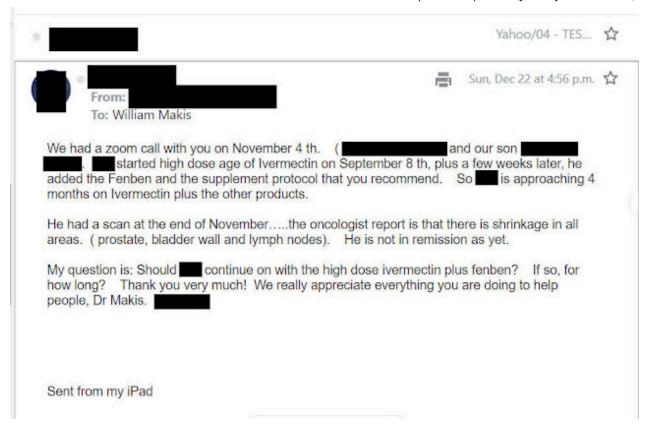

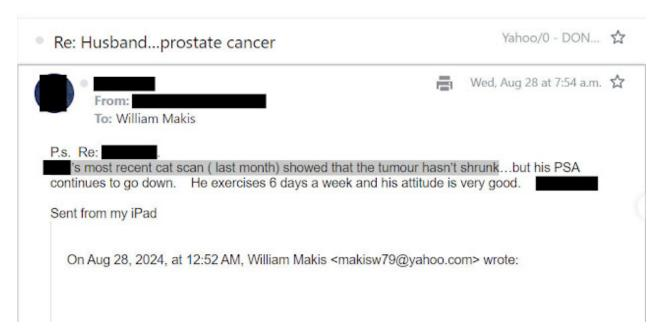

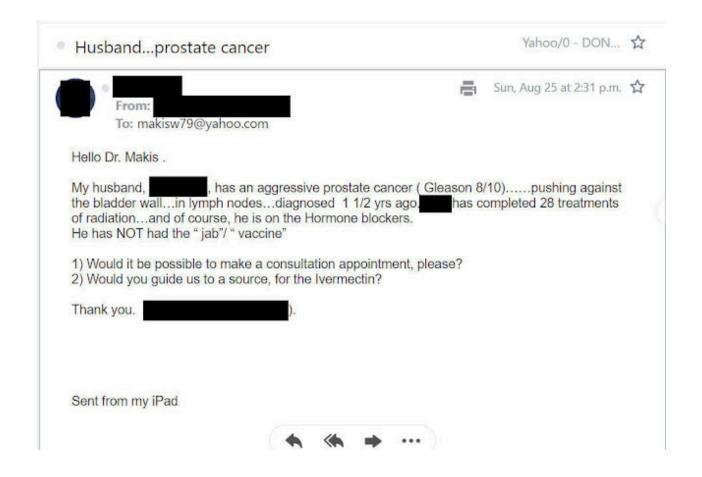

Case 8: December 2024

Case shared by Dr William Makis (X/Twitter):

IVERMECTIN and FENBENDAZOLE Testimonial - 60s year old Early Stage Prostate Cancer patient, Gleason 7, PSA drop 4.6 to 2.46 in 35 days!

60s year old Prostate Cancer patient, new diagnosis, Gleason 7 (3+4 and 4+3) with bilateral disease.

Major US Cancer Center gave this assessment:

"Overall, I think you will eventually come to need treatment of your prostate and because you appear to have bilateral disease, whole gland treatment is likely the best cancer strategy. Whether undergoing treatment now, or observing for a bit longer is the best route depends on your goals. We can consider radical prostatectomy...I'm less enthusiastic about radiation treatment as you are very young and likely to experience the secondary effects of radiation on your normal tissue as you age."

Pretty standard stuff from a famous large US Cancer Centre that is stuck in the "Big Pharma quidelines" era with zero creative thought.

Patient did about a month of Fenbendazole 222mg Joe Tippens Protocol, then I got involved.

We started a high dose Ivermectin/Fenbendazole Protocol: 1mg/kg/day Ivermectin working up to 2mg/kg/day 888mg/day Fenbendazole.

Results one month later:

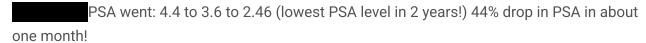

- Transient visual symptoms affect some patients at Ivermectin doses above 60mg. They tend to go away with time.
- Why the high dose Ivermectin/Fenbendazole regimen?
- young patient
- "A Gleason Score of 4+3 represents a moderately aggressive form of prostate cancer."
- "bilateral disease at the prostate apex plus an additional region with cancer at the base."
- I find that Ivermectin and Fenbendazole are well tolerated and it's very rare to see any issues on bloodwork.

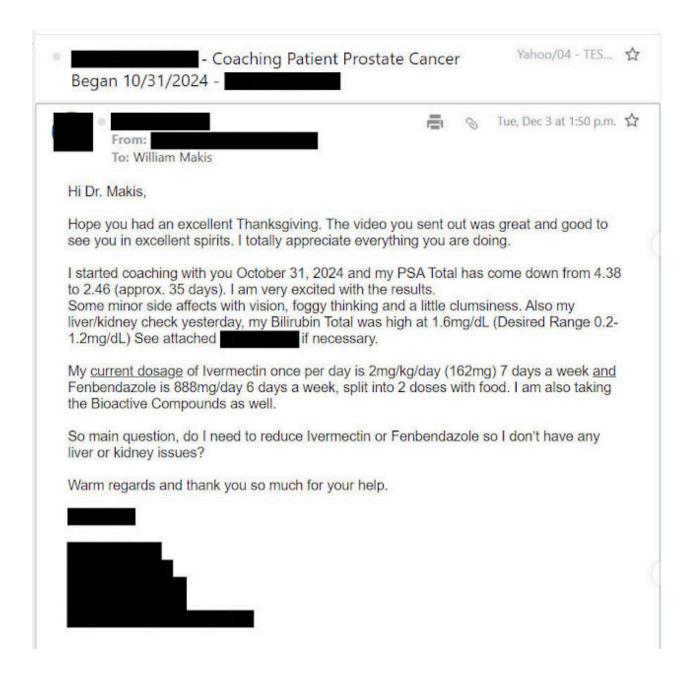

Case 7: November 2024

Case sharing by Dr William Makis (X/Twitter):

IVERMECTIN and FENBENDAZOLE Testimonial - Stage 4 Prostate Cancer patient - PSA drops 1533 to 968 in 12 days - is fatigue and bone pain normal?

Stage 4 Prostate Cancer patient:

Started Ivermectin 1mg/kg and Fenbendazole 1000mg 3 days on 4 days off.

In 12 days PSA drops 1533 to 968 (37% drop). Abdominal cancer lymph nodes disappeared.

To be honest, that's a lot of cancer cell killing over a very short period of time!!

That will cause a great deal of FATIGUE. That's to be expected.

Bone pain? Also. As cancer cells in bone get killed, the inflammation can also cause bone pain. That will heal over time

This gentleman is on his way to becoming cancer free.

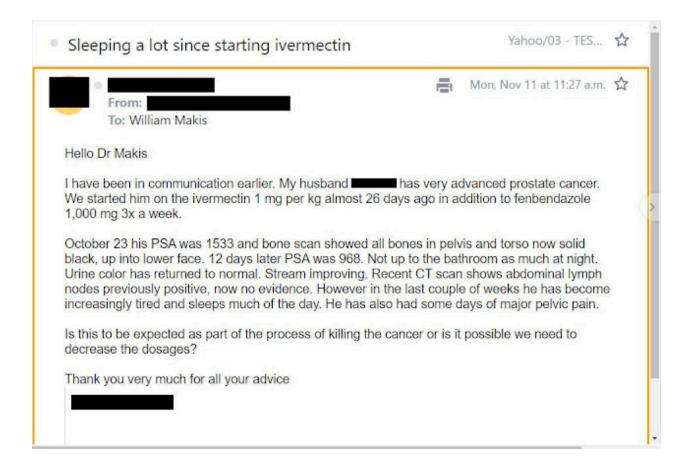

Case 6: November 2024

Case sharing by Dr William Makis (X/Twitter):

IVERMECTIN and FENBENDAZOLE Testimonial - Stage 4 Prostate Cancer patient from Ecuador, Gleason 8, goes on Protocol and PSA drops from 800 to 18 in 3 months!

Patients from around the world (hello Ecuador!) are benefiting from Ivermectin and Fenbendazole repurposed drug combination Protocols.

This was an Intermediate Dose Protocol, with a starting dose of Ivermectin of 1mg/kg/day and a Fenbendazole dose of 222mg to 444mg a day.

Additional benefit with a ketogenic diet! Now this is only 3 months in, but I think PSA 800 to 18 is good progress so far.

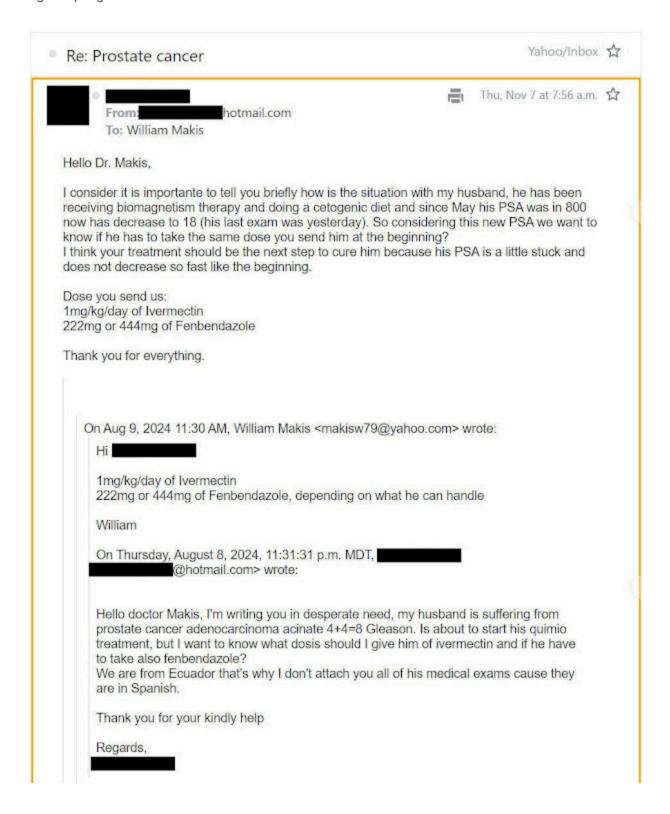

Case 5: October 2024

According to Dr William Makis (X/Twitter):

IVERMECTIN & FENBENDAZOLE in very aggressive Stage 4 Prostate Cancer

"We reached our goal of bringing my PSA Score down to 0.02 quite quickly. Doctors were surprised at how quickly this happened."

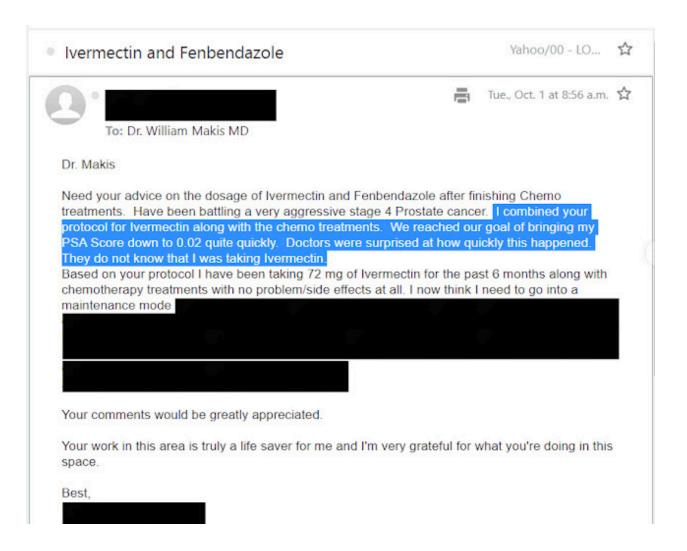

Case 4: December 2022 (Updated August 2023)

I wish to share more good news. Since our texts, December 2022/January 2023, my husband has had two more PSA tests. Here is the recap of his tests. Lenny's PSA continues to drop, as he continues to take the Panacur C daily.

Lanny - PSA Test Results

8.0 = Lanny's PSA upon being diagnosed with prostate cancer, August 2021 Before Lanny 'started' radiation therapy, he had THREE WHOLE MONTHS of Panacur C daily. Lanny's doctor said any PSA under 1.0 is considered CANCER-FREE.

0.8 = Lanny's PSA after 3 months of Panacur C — BEFORE radiation therapy, October 2021 Lanny told his doctor about taking Panacur C, when the doctor told Lanny that his PSA was 0.8 (according to that very doctor, this PSA denotes cancer-free; however, this same doctor gaffed off the Panacur C and cancer-free PSA with NO explanation).

0.09 = Lanny's 30-DAY POST RADIATION PSA TEST, WHI CH DENOTES WAAAY CANCER-FREE, February 2022 Still no comment from any doctor . . . and I'm not anticipating one.

PSA Updates: 0.08 = February 2023

0.06 = June 2023

December 2022

Lanny was diagnosed with prostate cancer August 2021. 8.0 = Lanny's PSA upon being diagnosed with prostate cancer.

Lanny's doctor said any PSA under 1.0 is considered CANCER-FREE.

Before Lanny started radiation therapy, he had THREE MONTHS of Panacur C daily.

0.8 = Lanny's PSA after 3 months of Panacur C - BEFORE radiation therapy.

Lanny told his doctor about taking Panacur C, when the doctor told Lanny that his PSA was 0.8 (which, according to that very doctor, this PSA denotes cancer-free; however, his doctor gaffed off the Panacur C and cancer-free PSA with NO explanation).

0.09 = Lanny's 30-DAY POST RADIATION PSA TEST, WHICH DENOTES WAAAY CANCER-FREE.

Still no comment from any doctor and I'm not expecting any.

BTW, Lanny made a personal decision to continue using Panacur C as cancers are notorious for returning.



Case 3: September, 2022

My husband was diagnosed 8 months ago.. Feb 1st of this year,, with a aggressive form of prostate cancer that had already metastasized into his lymph nodes and bones. He had fractures throughout his spine, ribs and pelvis. Adams bone scan showed cancer in his bones from his skull,, facial bones, clavicle, sternum right rib cage and most of his spine and pelvis.. His oncologist (we've since changed) waited 7 weeks to start any hormone therapy or chemotherapy and told us radiation wasn't even an option. Only 6 rounds of doxi. He sat at our first office visit Feb 2nd and told my family that the #1 man in our lives would be gone within 18 months. His psa was 140, Gleason score of 9. He was diagnosed full blown stage 4-5 cancer. This was completely unacceptable. Absolutely devastating to our world. My husband is 55 yrs old.. We have 8 children and 8 grandchildren. Our last 2 kids had just moved out a year before.. this was our time.. We had always talked about IF cancer ever came about for either of us we would research alternative treatments. We fear medical poison as much as the cancer itself..

Thank God my husband's cousin connected us with a angel that gave us all the information we needed on a product meant for animals, fenbendazole and even sent us 2 bottles of fenbendazole. Has since supplied us with bottles when needed.

So week 2 post diagnosis Adam started his 222mg of fenben.

Case 2: March, 2022

I received the awful news two years ago from my Urologist that I have prostate cancer. The doctor wanted to prepare me for surgery immediately, but I refused to go for surgery. I was very afraid and gave up hope at some point till I discovered the fenbendazole protocol. Thanks to reaching out to a couple of people who have been on the course before and after sharing their stories with me I decided to take the protocol on with full commitment.

Case 1: June, 2022

After having two scans and a biopsy and being told that I have stage 1 prostate cancer .I was told by a friend about Fenbendazole. After taking it for a year I had another M.R.I. and biopsy and the cancer is gone. Like a miracle.

Used: Fenbendazole, Vitamin E

20. Sarcoma

Case 2: IVERMECTIN & FENBENDAZOLE for Stage 4 Spindle Cell Sarcoma

Dr William Makis shared on X/Twitter (November 2024):

IVERMECTIN & FENBENDAZOLE Testimonial - 70 year old woman with Stage 4 Spindle Cell Sarcoma gets 60% tumor shrinkage & multiple metastases disappear with low dose protocol 70 year old woman with Stage 4 Spindle Cell Sarcoma originally in the right leg, with lung metastases.

She took the following:

Palliative chemo (was not expected to help and it's all the doctors had left to offer)

222mg Fenbendazole 3 days on / 4 days off (Joe Tippens Protocol)

12mg Ivermectin 3 days on / 4 days off

Unexpected Results: tumor shrinkage by 60% & disappearance of multiple lesions (!!)

My Take...

Spindle Cell Sarcoma is a cancer that's notoriously difficult to treat.

The response rate of chemo is on the order of 20% (which means 80% of patients don't see ANY improvement). The ones who respond see minimal results.

To get tumor shrinkage by 60% and disappearance of multiple lesions is stunning. The chemo was palliative and was not expected to help in this case.

So yes, it wasn't the chemo. Sorry.

And these were VERY LOW doses of Ivermectin & Fenbendazole!!

I tend to suggest higher doses as cancer killing with Ivermectin & Fenbendazole is dose dependent.

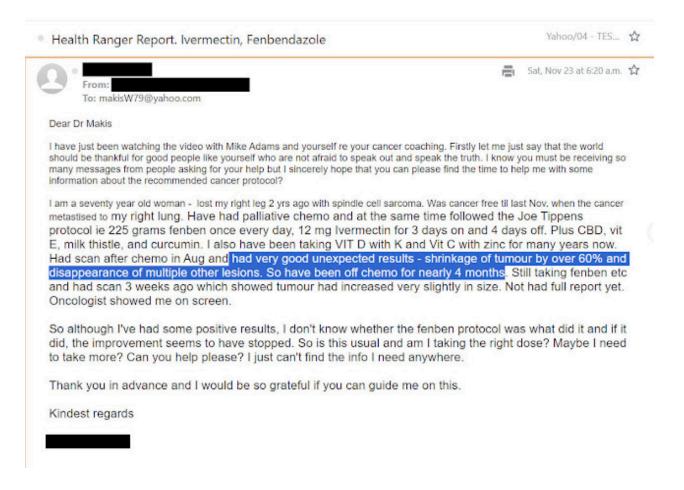

The response rate to chemotherapy for soft tissue sarcoma, including spindle cell sarcoma, varies by study and treatment:

- Doxorubicin: The response rate for doxorubicin monotherapy is around 20%.
- Doxorubicin and ifosfamide: The objective response rate for doxorubicin and ifosfamide is around 20–30%.
- Doxorubicin and trabectedin: When combined, doxorubicin and trabectedin can shrink tumors enough to allow for surgical removal in 20% of patients.
- Talimogene laherparepvec and pembrolizumab: In a phase 2 trial, the best overall objective response rate was 35%.

Case 1: September, 2023

Condition: Alveolar Rhabdomyosarcoma

When my 13 year old son was diagnosed, I basically became a cancer researcher!

I discovered a few new very promising treatments that are close to being ready for pediatric use, and I also came across Joe Tippen's story. I joined a couple of large, international Facebook groups related to the Protocol, which are by far the most positive of all of the cancer-related groups I'm in, and have the most success stories. I connected with a mom in the group whose 2 year old has the same type of cancer as my son, which had spread to his lymph nodes during frontline chemotherapy treatment. She started him on Fenben and his next 2 scans so far have been clear!

I would do anything to help my son beat the odds, and I came to the conclusion that it would be far more dangerous NOT to give him repurposed meds than to give them.

My husband supported my decision, but wanted some medical oversight, which we have received from Heal Navigator.

We noticed an improvement in our son's energy level and general health after just 2 days of giving him the Fenben! He had zero side effects, besides feeling a lot better.

I hope and pray that is a sign that it's doing what we need it to! If you're hesitating about getting started, I would encourage you to go for it!

Protocol components used: Fenbendazole, Curcumin, Milk thistle, Ivermectin, Vitamin D3, Claritin, Melatonin, Propranolol, Niclosamide, Mushroom blend, Omega 3, Papaya Leaf Extract as needed to raise blood counts.

Conventional treatments: Radiation, Chemotherapy

21. Skin Cancer

Case 5: Basal Cell Carcinoma (BCC)

In this December 2024 case report published by Canadian Oncologist Dr. William Makis, we note the pictorial resolution of basal cell cancer [BCC] to the point that the patient may have to cancel his appointment for a planned surgical removal. One cannot surgically remove a basal cell cancer [BCC] that no longer exists.

This gentleman reports he is a long-time reader of Dr. Makis and was particularly interested in his reports of Fenbendazole and Ivermectin. He contracted basal cell cancer on his face in February or March of 2024, and did what most of us would do - he booked an appointment with his GP in June 2024, apparently the first available.

The soonest he could get scheduled for the Dermatology referral was sometime in November. Having nothing to lose, he decided to apply Fenbendazole paste per the articles he had

previously read, and to his pleasant surprise the persistent non-healing skin cancer of seven months began to shrink in size.

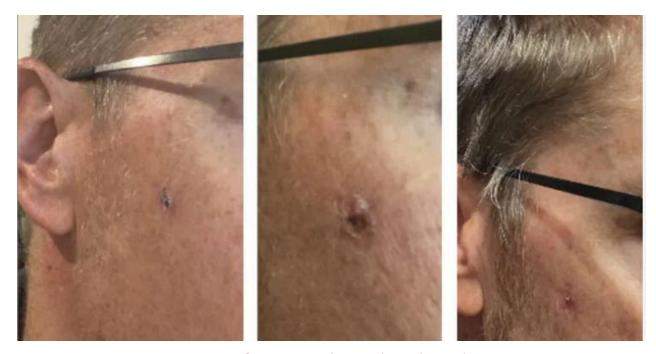

FenBen Treatment from September 25 through October 28, 2024

By the time of his November Dermatology appointment, there was very little to biopsy, yet it was done. He reports the Dermatologist was not the least bit interested in his tumor shrinkage with the Fenbendazole paste. Instead, the Dermatologist booked him for a tumor removal appointment three months later in February 2025.

The patient continued to apply the paste for the next month following the November biopsy, and here is what the BCC looked like as of December 6, 2024.

I'm booked for early Feb to have it removed. It took a couple of weeks for the scab to fall off after the biopsy, and this is how it looks now:

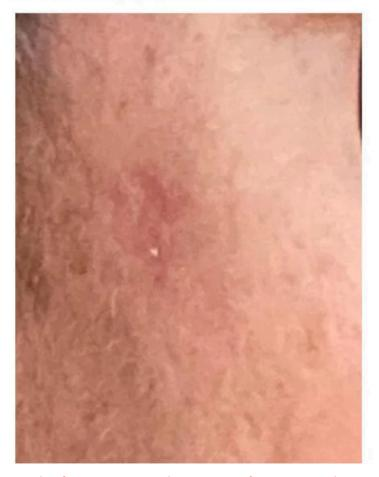

Result of FenBen Topical Treatment from September 25 through December 6, 2024

He writes,

"I'm still treating it once a day with Safeguard 10% Fenbendazole and it seems to still be improving. So I'm undecided about whether I need to have anything removed. I guess I'll see how it goes over the next while. Maybe it's deep into the tissue despite having improved the surface cells. No idea."

Dr. Makis writes in response that patients who take matters into their own hands seem to do better.

Case 4: Melanoma (Skin Cancer)

Shared by Dr William Makis (X/Twitter) - Last Edited: October 2024:

FENBENDAZOLE Testimonial in Stage 4 Melanoma Cancer patient - didn't listen to Oncologist's advice to stop Fenben, and is now cancer free.

There is a key lesson here. The Oncologist gave the opposite advice of what was good for the patient. That's because the Oncologist was following Cancer Guidelines set by Big Pharma (like Pfizer). If this patient had followed his Oncologist's advice and stopped the Fenbendazole, he would still have active Stage 4 melanoma metastases with a much worse prognosis. Maybe he'd already be dead. How do you know if you have a good Oncologist? Ask them how many COVID-19 Vaccines they took! The only correct answer is "0".

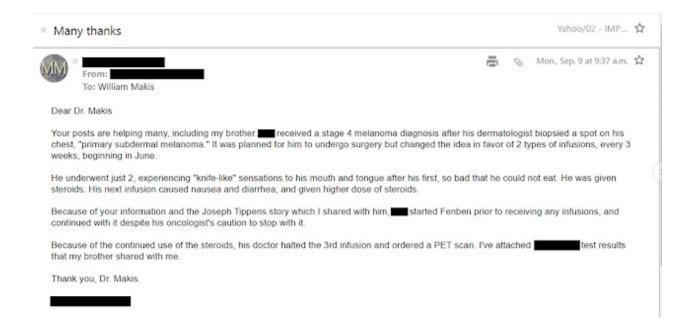

Case 3: May, 2022 - Squamous Cell Carcinoma

In September 2021, I went to the cancer clinic to get my second PET scan done after receiving the news in March 2021 that I have been diagnosed with cancer, and learnt that day that my tumor has shrunk to half the size it first was. There were still signs of lymph nodes increasing or being classified as unknown results. I continued the use of the fenben protocol along with a whole bunch of other supplements to take on a daily basis, as within 5 months results improved in comparison to a whole year of fighting off the protocol before with little to non improvement in results. I strongly believe in this protocol and in case you wondered – I am not on any chemotherapy/radiation/immunotherapy or any other western medicine use – this is a full on natural and holistic journey I went on, and I am happy to share my current protocol with all cancer patients out there:

- Serrapeptase (at midnight)
- Vit D & K2, Tudca 500mg, Graviola 1ml (on an empty stomach)

- Varies supplementation with breakfast (like Vit C & B complex, probiotics, fish oil, curcumin, etc. along with fenben 888mg)
- Multi-vitamin, turkey tail extract, fenben 888mg, and B17 apricot seed (with dinner)
- Some more other supplements just before bed (like magnesium, Vit C, Graviola, high dose of melatonin, coffee enemas, etc)
- Detox baths (1 x week)
- Frequency music (before bed designed to kill cancer cells)
- Mainly following a plant-based diet
- Protein intake is limited to certain meats
- Fresh whole foods/vegetables
- Healthy fats only

I trust that this protocol I am following will guide a lot of people out of their state – just belief and trust the process along with the support from others who have been through this before. Good luck.

Case 2: October, 2022

In February and March of this year I was diagnosed with stage four melanoma. It had metastasized to my brain, lymph nodes, right lung, adrenal gland and right hip. My daughter pointed me to Joe's story and this site. I started taking the fenbendazole protocol even before my oncologist gave me her treatment plan using Immuno therapy. The oncologist said that it had about a 30% success rate but not to expect any great results on the first scan after 4 treatments.

I had a PET scan last week and the results were almost too good to be true. Cancer basically gone. The tumor in my right lung had shrunk to less than half the size it was on the first PET scan. The uptake on that tumor decreased from 19.9 to 2.6. I was told by her that an uptake of less than 4.0 is no longer considered as cancerous.

I have been on the fenbendazole protocol for 166 days now. I received 4 immunotherapy injections using 2 different drugs. I can't say for sure what definitively gave me these great results. Draw your own conclusions but I think the fenbendazole was largely responsible for the great results.

Case 1: January, 2022

At first me and my partner were unsure about trying alternative treatments in addition to the radiation my partner receives. With the help from a holistic healer and referrals from a couple of people in our community, we found out about the fenbendazole protocol and started to add the protocol along with a few other supplements to my partner's daily intake/routine to aid in

fighting the skin cancer on his neck.

22. Throat Cancer

December, 2021

I never knew that the day would surface for me to find out that I got diagnosed with cancer. My life turned upside down in seconds that day and ever since I have been doing research upon research – reading and gathering all the information I could get on the prognosis of my cancer and the treatments that are out there to help fight what is called HPV Squamous Cell Carcinoma (throat cancer). I ended up taking fenbendazole (dose of 2000mg) after a consultation with a holistic doctor who examined it with added supplements to the fenben protocol the doctor has put me on.

23. Thymus cancer

October, 2022

Condition: Thymus cancer

Was diagnosed with Thymic Carcinoma 06/2022. Just finished week 8 of 12 week chemotherapy. I have been taking fenbendazole, curcumin, vit D & K, and CBD oil. We will do another PET scan in October and I fully expect the tumors to be completely gone or greatly reduced. Will update with the results asap. Blessings to all.

24. Tongue Cancer

Dr William Makis shared a case report on X-Twitter (Dec 2024):

IVERMECTIN & FENBENDAZOLE & Topical Ivermectin Testimonial - 70s year old US patient with Squamous Cell Carcinoma of Tongue seeing improvement - mainstream doctors coming on board!

I have a 70s year old US patient with a bad case of tongue cancer (squamous cell carcinoma)

Mainstream Oncology has offered to resect her tongue.

We started a high dose Ivermectin and Fenbendazole Protocol with one extra feature: topical Ivermectin cream applied twice a day.

Ivermectin 1mg/kg/day Fenbendazole 888mg/day Topical Ivermectin applied to tongue lesion twice a day

One of her physicians contacted me:

"started on your protocol for a tongue neoplasm...She's noticed significant improvement in tumor size of the last few months...we would be in contact throughout treatment...thanks for all that you're doing!"

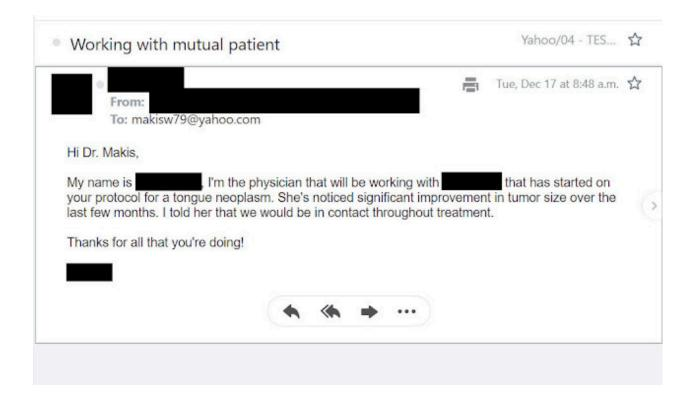

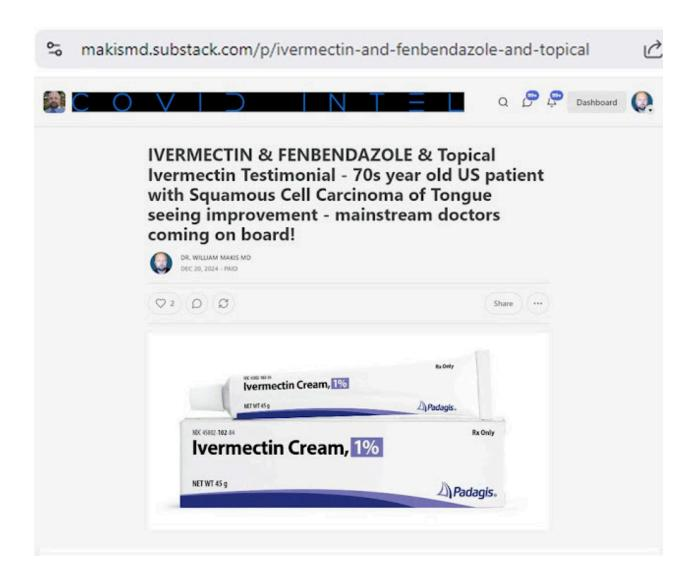

25. Turbo Cancer, Fenbendazole and Ivermectin

Experts are seeing a puzzling rise in cancer in people under 50 that appears biologically different from late-onset cancers. While some claim cancer rates have been rising for decades and attribute the increase to sugary drinks, lifestyle, and sleep disruptions, others say mRNA COVID-19 vaccines have caused an emergence of "turbo cancers"—and U.S. regulatory agencies have not addressed the ever-growing problem.

Read More: Ivermectin and Fenbendazole: Treating Turbo Cancer - Dr William Makis

26. Uterine cancer

May, 2023

My 81 yo mother, Virginia, found out she had recurrent Endometrial Uterine Cancer back in

Sept 2022. Stage 4 and Mets to abdominal area, lymph nodes, chest cavity and lungs. Radiation was not an option and she opted out of chemo, which would have only bought her a few extra months but would have made her very sick and weak. The doctor put her on a Hormone Blocker to keep it from growing any more. (But if in the lymph nodes, does it really stop it??) The Dr. sent her home to be under Hospice care for the remainder of her short time left on this earth.

I was not ready to accept this!! (Plus, my father has dementia and desperately needs her!) I prayed to God to give us wisdom and guidance. Within 24 hrs., three people approached me about the Joe Tippen Protocol, which I had never heard of at that time. I figured I might ought to listen so I googled and got sucked in! I started learning everything I could learn about it. Then I presented it to mom. She said, "Well, what do we have to lose!?!?"

So, in Oct, through prayer and God's guidance, I got her up and running on "things" (FenBen, Tudca, Serrapetase, Tumeric, High-Dose Melatonin, Turkey Tail, Apricot Seeds, drinking Baking Soda water, and rubbing on Frankincense). She has been very weak this whole time so we weren't sure if it was working or not. We planned her funeral, etc....

Then, 5 mo later, her Dr insisted she have another scan. She was very apprehensive but agreed. We (including the dr) were blown away by the results!!! The tumors are either gone or have shrunk considerably!!!! (All but ONE, which basically has stayed the same). All of the ascites (malignant fluid all in her Ab area) was GONE!! The Doctor patted himself on the back but WE PRAISE GOD AND FENBEN!!!

We take one day at a time and hope and pray for the best for years to come but, for today, things are going well!!! (Other than her weakness)

*UPDATE: I added her protocol as a picture so take notice for those interested.

A	В		С	D		
MEDICINE	DOSAGE		PURPOSE	ORDERED	MISC.	PRICE
BI7 Apricot Seeds Capsules	ld		Fights against cancer	Amazon	"My Power Seeds"	
Baking Soda	1 1/2 tsp./2d		Alkaline (Cut thru acid)	Walmart	S&S/6 mo.	.80/16 oz.
Curcumin Tumeric (UltraCur)	2x/d		Antioxidant, Anti-infl.	Pharmacy Plus in OK 580-795-7322		\$25.00/mo.
Frankincense Oil	3 drops	2-3x/d	Fights against cancer	THE RESIDENCE OF THE PROPERTY OF THE PARTY O	Rub on feet (bottoms)	\$104.00
Fenben (Dog DeWormer)	500m	g/2d	Fights against cancer	Happy Healing Store		\$100.00
Hormone Therapy (Megastrol)	40mg/3d		Blocks hormone fed cancer	Walgreens		\$10.00
HiDose Melatonin	60mg/ld	at night	Oxidation	Happy Healing Store		\$50.00
Serrapeptase	240,000	SPU/Id	Rids body of dead cancer cells	Amazon	5&5/5 wks. \$	16.00/2 mo.
Tudca	500mg/2d		Liver support (due to FenBen)	Amazon	5&5/8 wks.	\$27/mo.
Turkey Tail Mushroom	1000m	g/2d	Immune System	Amazon	5&5/2mo. \$	23.00/mo.
	1000	y	Allimate System	Amazon	5&5/2mo. \$	23.00/n



January, 2023

Condition: Endometrial carcinoma

In May 2021 I was diagnosed with stage IV endometrial carcinoma. I went through 6 months of hard chemo and 12 months of Maintenance chemo. March 2022 I started fenbendazole working up to 2000 mg a day, along with other supplements. I had a consult this month with Zahara, and she recommended tweaking a few things and adding a few more supplements. I worked hard on my mindset and made sure I surrounded myself with positivity. I received the best news today I could hope for. No evidence of active disease. Never give up!

Conclusion

Remember that these references are based on case reports, which provide preliminary evidence. For more comprehensive information, consider exploring additional research studies and clinical trials. Always consult with your healthcare provider/s before making any treatment decisions.

Disclaimers:

- Please do not consider this guide as personal medical advice, but as a recommendation for use by professional providers. Consult with your doctor and discuss with her/him.
- Our aim here isn't to replace your doctors' advice. It is intended as a sharing of knowledge and information. Do take note that cancer is a continuous struggle between the immune system and the cancer cells. Cancer treatments are meant to assist the immune system in this battle.
- Cancer treatment should be part of a multi-modal approach in order to provide the best possible outcome. Diet and lifestyle changes are meant to run alongside conventional treatment. They are complementary, not alternative.
- Cancer care is a team effort with the patient at the centre. Care should be supervised
 and coordinated by a primary healthcare provider. Patients with cancer should consult
 with their regular oncologist as well as an integrative provider/oncologist, in addition to
 their primary care provider and the supporting nurses, dieticians and other allied
 healthcare professionals.
- While the term 'alternative' might imply opposition to conventional oncology, we prefer 'complementary,' 'integrated,' or 'holistic.' These terms better reflect the role of these strategies as part of a personalized value-added menu of strategies, ensuring the most effective and safe solutions for patients.

Sources and References:

- FENBENDAZOLE and CANCER at least 12 Anti-Cancer Mechanisms of Action Dr
 William Makis
- Targeting the Mitochondrial-Stem Cell Connection in Cancer Treatment: A Hybrid Orthomolecular Protocol
- https://healnavigator.com/fenbendazole-cancer-success-stories-and-testimonials
- https://www.fenbendazole.org/category/case-reports/

Find Integrative Oncologists in USA, Mexico, Europe or Asia

While the potential anti-cancer properties of fenbendazole are intriguing, it's crucial to approach with caution.

Consulting with an integrative healthcare expert is key to crafting a Fenbendazole protocol tailored to your unique health requirements.

To find integrative oncologists, check out "find integrative oncologists".

Related:

Mebendazole vs fenbendazole for cancer

Ivermectin vs Fenbendazole for Cancer

Top 10 Repurposed Drugs and Metabolic Interventions to Control Cancer

High dose IV vitamin C for cancer treatment

CAR-T vs CAR-NK - The Cancer Cell Therapy Showdown

Fenbendazole Protocol (Joe Tippens)

1. Fenbendazole: One Packet a Day

Fenbendazole 222 mg (1 gm of Panacur™ or Safeguard™) per day every day. It can be mixed with food such as yogurt or simply taken by itself.

It is advised to purchase Panacur C (powder) or Safeguard brands only, as both are regulated and have been consistent in third-party lab results.



Click here to buy Fenbendazole (Panacur C) on Amazon

* Please take note that the Panacur C on Amazon is available in three sizes (1 gram, 2 grams and 4 grams) of single dose packets.

2. Onco Adjunct Pathway 1: CBD, Frankincense and Nano C60 Carrier

Pathway 1: CBD Tincture: CBD has always been part of his protocol, but the new product will incorporate some important changes.

Click here to buy Onco Adjunct Pathway 1.

3. Onco Adjunct Pathway 2: Curcumin and Quercetin

Curcumin has always been part of Joe Tippens protocol, but even the product that he has previously recommended, Theracurmin HP, simply does not tackle the problem of absorption into the blood stream.

Click here to buy Bioavailable Curcumin

Click here to buy Bioavailable Quercetin

4. Onco Adjunct Pathway 3: Berberine

Click here to buy Bioavailable Berberine

Read More:

Joe Tippens Protocol Fenbendazole

Ivermectin and Fenbendazole: Treating Turbo Cancer

Fenbendazole: Questions Answered, Things to Know, Useful Tips

New & Improved Joe Tippens Protocol

In 2016, Joe Tippens was diagnosed with non-small-cell lung cancer with extensive metastatic disease. At the advice of a veterinarian friend, he took Fenbendazole together with nanocurcumin, and three months after starting these drugs his PET scan was completely clear.

Below is a modified version of the Joe Tippens protocol, as recommended by Canadian oncologist Dr. William Makis.

- Fenbendazole is commonly taken at 300 mg for six days a week, with doses increasing to up to 1 gram in cases of aggressive "turbo cancers." The original Joe Tippens protocol recommended the Panacur C brand of fenbendazole.
- Ivermectin (24 mg, 7 days a week) or in the case of severe turbo cancers up to 1mg/kg/day*.
- Adopting a healthy lifestyle is essential during this protocol. This includes
 eliminating sugar from the diet (BMJ 2023), consuming a nutritious, whole-food diet
 rich in fresh fruits and vegetables, avoiding ultra-processed foods (BMJ 2024), and
 minimizing stress.
- Bio-Available Curcumin (600mg per day, 2 pills per day 7 days a week).
- Vitamin D (62.5 mcg [2500 IU] seven days a week).

Adapted from: https://www.onedaymd.com/2024/11/fenbendazole-and-cancer-15-minutes-with.html

Note:

It looks like there are some heated discussions about fenbendazole suppliers. The debates among suppliers might be due to the increasing demand and varying quality of the product. If you're interested in the details of these discussions, you might want to check out: https://x.com/MakisMD/status/1837440610191524330.

^{*}You might need vitamin A if you are on ivermectin high dose. Talk to your doctor.

Read More: This article is part of the Winning the War on Cancer series.

cancer fenbendazole repurposed drugs winning the war on cancer



- Home
- About Us
- Contact Us
- Find a Medical Specialist
- Privacy Policy

Labels

Archive

Popular posts from this blog

Ivermectin and Fenbendazole: Treating Turbo Cancer - Dr William Makis

By Editorial Team - January 10, 2025



Ivermectin Resources Recently, I have seen tremendous demand for some sort of initial guidance "WHERE TO START" with High Dose Ivermectin for CANCER. I have two articles and a Video that go into depth: June 10, 2022 ...

READ MORE

Fenbendazole Joe Tippens Protocol: A Step-by-Step Guide (2024)

By Editorial Team - January 10, 2025



If you have been diagnosed with cancer, or have a loved one that is suffering from cancer, chances are you have heard about the Joe Tippens Cancer Protocol. The Fenbendazole Cancer Protocol has been gaining rapid intere

READ MORE

FENBENDAZOLE and CANCER: "15 Minutes with Dr. William Makis"

By Editorial Team - December 20, 2024



Transcription (emphasis 2SG - 2nd Smartest Guy): Hi, everyone. Welcome to another episode of 15 minutes with Dr. Makis, my new hard hitting medical podcast. This episode is about fenbendazole and cancer. I will give you is ...

READ MORE

Fenbendazole: Side Effects, Safety and Dosage in Humans (2025)

By Editorial Team - December 31, 2024



Fenbendazole is a broad spectrum anthelmintic used against gastrointestinal parasites including: giardia, roundworms, hookworms, whipworms, the tapeworm genus Taenia (but not effective against

READ MORE

Fenbendazole: Questions Answered, Things to Know, Useful Tips - Ben Fen

By Editorial Team - January 04, 2025



Readers ask a variety of questions regarding the use of fenbendazole. This article is mainly a result of those questions and has been in the hopper for quite a while. It is long overdue as it contains items of importance that, if

READ MORE

Ivermectin, Fenbendazole and Mebendazole in Cancer: 2024 Peer-Reviewed Protocol in Cancer

By Editorial Team - January 07, 2025



We are pleased to announce that the first-of-its-kind protocol utilizing Ivermectin, Mebendazole, and Fenbendazole for cancer treatment has been peer-reviewed and officially published on September 19, 2024. Spearhead ...

READ MORE

Fenbendazole for Humans: Safety and Efficacy Examined (2025)

By Editorial Team - January 11, 2025



Fenbendazole is a broad spectrum anthelmintic used against gastrointestinal parasites including: giardia, roundworms, hookworms, whipworms, the tapeworm genus Taenia (but not effective against

READ MORE

12 Types of Zinc Supplementation and Absorption 2025

By Editorial Team - January 04, 2025



Zinc is a powerful immune nutrient known for its benefits for providing immune health support and anti inflammation as well as for improving cold and respiratory symptoms, wound healing, acne reduction, and lowering the second second

READ MORE

FENBENDAZOLE in Stage 4 Cancers - the 2021 Stanford University Case Series

By Editorial Team - December 16, 2024

Case Report, Clin Oxeo Class Rep VII. 4 Issue: 2
Fenbendazole Enhancing AntiSeries
Ryan S Chiang¹¹, All B Syeff, Javasthan L Wright¹¹,
Strikuss¹¹
Topputment of Medicine, Stanford University Medi
Topputment of Radiology, Stanford University Medi
Topputment of Radiology, Stanford University Lond
Topputment of Radiology, Stanford University Lond
Topputment of Radiology, Stanford University Lond
Stanford, CA, United Stanse
Topputment of Medical Chocology, Department of Medi
Stanford, CA, United Stanse
Topputment of Medical Chocology, Department of Medi
Stanford, CA, United Stanse
Topputment of Medical Chocology, Stanford Medical Chocology, Stanford, CA, United Stanse
Topputment of Medical Chocology, Stanford, CA, United Stanse
Topputment of Medical Chocology, Stanford, CA, United Stanse
Topputment of Medical Chocology, Stanford Ch

What is the "Stanford Fenbendazole Protocol"? I bet you've never heard of the "Stanford Fenbendazole Protocol" for treating Cancer. Yet, it exists. But it's heavily suppressed by search engines and mainstream Oncology,

READ MORE

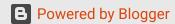

Copyright © 2013 - 2025 · OneDayMD.com · All Rights Reserved

Labels